REVIEW

Open Access

CrossMark

Tau PET imaging: present and future directions

Laure Saint-Aubert¹, Laetitia Lemoine¹, Konstantinos Chiotis¹, Antoine Leuzy¹, Elena Rodriguez-Vieitez¹ and Agneta Nordberg^{1,2*}

Abstract

Abnormal aggregation of tau in the brain is a major contributing factor in various neurodegenerative diseases. The role of tau phosphorylation in the pathophysiology of tauopathies remains unclear. Consequently, it is important to be able to accurately and specifically target tau deposits in vivo in the brains of patients. The advances of molecular imaging in the recent years have now led to the recent development of promising tau-specific tracers for positron emission tomography (PET), such as THK5317, THK5351, AV-1451, and PBB3. These tracers are now available for clinical assessment in patients with various tauopathies, including Alzheimer's disease, as well as in healthy subjects. Exploring the patterns of tau deposition in vivo for different pathologies will allow discrimination between neurodegenerative diseases, including different tauopathies, and monitoring of disease progression. The variety and complexity of the different types of tau deposits in the different diseases, however, has resulted in quite a challenge for the development of tau PET tracers. Extensive work remains in order to fully characterize the binding properties of the tau PET tracers, and to assess their usefulness as an early biomarker of the underlying pathology. In this review, we summarize recent findings on the most promising tau PET tracers to date, discuss what has been learnt from these findings, and offer some suggestions for the next steps that need to be achieved in a near future.

Keywords: Tau, Positron emission tomography imaging, Neurodegenerative diseases, Tracer development, Biomarker, Clinical research

Background

The hyperphosphorylation and abnormal aggregation of tau, a microtubule-associated protein essential to neuronal stability and functioning, is implicated in various neurodegenerative diseases, labelled as *tauopathies*. The most common of these is Alzheimer's disease (AD) [1]. One of the main pathological hallmarks of AD, along with the formation of amyloid-beta (A β) plaques, is the aggregation of tau into paired helical filaments (PHFs) and, subsequently, into neurofibrillary tangles (NFTs). Neuropathological studies have indicated that the regional distribution of NFTs follows a stereotypical pattern in AD, defined according to six successive "Braak stages" [2]: in the first two stages, NFTs are limited to

* Correspondence: agneta.k.nordberg@ki.se

the transentorhinal region (I-II), before spreading to limbic (III-IV), and isocortical association areas (V-VI). Other types of tau deposits are characteristic of various tauopathies. These deposits exhibit distinct regional distributions in the diseased brain [3], and may be composed of different tau isoforms. Indeed, there are six different isoforms of tau, formed by alternative mRNA splicing of the microtubule-associated protein tau (MAPT) gene. More importantly, the inclusion or exclusion of the exon 10 results in either 3 repeats (3R) or 4 repeats (4R) of the microtubule binding domain being transcribed in the tau protein, respectively [4]. While the 3R/4R ratio is 1:1 under physiological conditions and in patients with AD, tangle predominant senile dementia and chronic traumatic encephalopathy, 3R isoforms are dominant in Pick's disease and 4R isoforms are dominant in corticobasal degeneration (CBD), progressive supranuclear palsy (PSP) and argyrophilic grain disease [5]. The role of tau aggregation in the pathophysiology of these neurodegenerative diseases, however, remains



© The Author(s). 2017 **Open Access** This article is distributed under the terms of the Creative Commons Attribution 4.0 International License (http://creativecommons.org/licenses/by/4.0/), which permits unrestricted use, distribution, and reproduction in any medium, provided you give appropriate credit to the original author(s) and the source, provide a link to the Creative Commons license, and indicate if changes were made. The Creative Commons Public Domain Dedication waiver (http://creativecommons.org/publicdomain/zero/1.0/) applies to the data made available in this article, unless otherwise stated.

¹Department NVS, Center for Alzheimer Research, Division of Translational Alzheimer Neurobiology, Karolinska Institutet, Novum 5th floor, 141 57 Huddinge, Sweden

²Department of Geriatric Medicine, Karolinska University Hospital Huddinge, Stockholm, Sweden

unclear. This is why the accurate, specific targeting of tau deposits in vivo in the brain would be highly valuable. However, this has historically been a formidable challenge for the scientific community.

Until very recently, it was only possible to observe tau deposits by immunohistochemistry in post-mortem tissue using specific antibodies, and the load of tau protein in the brain was only able to be measured in vivo using invasive indirect methods such as measuring the concentration of the protein (total- and phospho-tau) in the cerebrospinal fluid (CSF). Because tau - unlike Aß plaques - aggregates primarily intracellularly (Fig. 1), it may be more difficult to access in vivo. However, over the past 5 years, a great effort has been ongoing to develop selective tau tracers for positron emission tomography (PET) imaging [6]. The emergence of promising tau-specific PET tracers, which are now available for clinical evaluation, has been a major breakthrough in research on AD and other related diseases. Specifically, it holds promise for exploring the regional patterns of tau deposition in vivo in different pathologies, discrimination between neurodegenerative diseases, and monitoring the spread of tau along disease progression. In addition, the combination of these tau tracers with other existing biomarkers bears great potential to help, in the times to come, discriminate between different pathologies, and, possibly, different tauopathies.

There is a fast increasing number of publications reporting findings on the recently developed tau PET tracers (Fig. 2). In this review, we summarize and discuss what has been learnt so far and suggest possible directions for the near future in tau imaging.

Main text

Development of tau-specific tracers

In addition to the characteristics required for a radiotracer to be a good candidate for a PET tracer [7-9], targeting cerebral tau represents an even greater challenge, for several reasons [10]. For example, tau is located both extra- and intra-cellularly, and hence the tracer must be able to cross the cell membrane. Over the past decade, several molecules have been suggested as potential tau PET tracers but many of those lacked sufficient specificity and selectivity [11, 12]. Based on both in vitro and in vivo results, three families of radiotracers have to date shown promise as specific tau PET tracers: the aryquinoline derivatives THK5117 (and the (S)-form THK5317) and THK5351, developed at Tohoku University, Japan

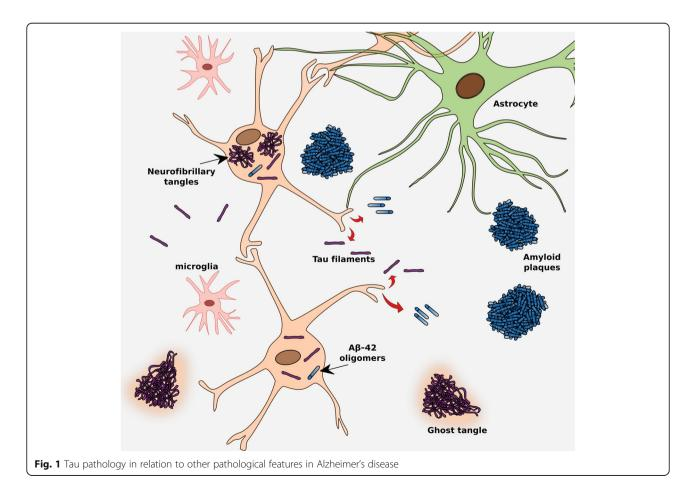

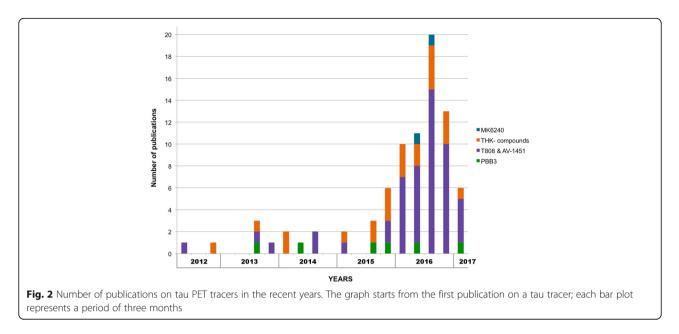

[13–16]; the pyrido-indole derivative AV-1451 (also known as T807 and Flortaucipir), owned by Eli Lilly and originally developed by Siemens [17, 18]; and the phenyl/pyridinyl-butadienyl-benzothiazole/benzothiazolium derivative PBB3 (Chiba, Japan), derived from the same tracer family as the A β ligand Pittsburgh Compound B (PIB) [19, 20] (see Fig. 3 for chemical structures). This review focuses on these three families.

Preclinical evaluation of the tau-specific tracers Evaluation of tracers in vitro in brain tissue and ex vivo in animal model

The in vitro binding affinities of the promising tracers mentioned above have been well described in the literature, and the findings are summarized in Table 1. The binding affinity to tau deposits was determined using in vitro binding assays in AD brain homogenates and/or autoradiographies, depending on the tracer [14, 15, 21–24]. All tracers showed good affinity and exhibited a binding pattern on autoradiograms in human AD brain tissue, similar to the pattern of tau deposits revealed by immunostaining (Fig. 4) [15, 18, 24-28]. In addition, no selectivity towards $A\beta$ was found when comparing to amyloid tracers [15, 18, 22-24, 26, 28-30]. A recent study reported that the binding pattern of [¹⁸F]AV-1451 corresponded better with the immunostaining pattern of some antibodies than others, suggesting that AV-1451 binds preferentially to mature tangles rather than pretangles or extracellular "ghost" tangles [31]. This illustrates that morphological differences may affect the binding intensity of tau tracers.

Furthermore, several derivatives have been developed, especially in the THK family, with the aim of improving their specificity. With the same goal, studies have compared the specificity of the enantiomeric forms of THK tracers. The results indicated that the (S)-forms had better pharmacokinetic and binding properties, as well as lower white matter binding than the corresponding (R)-forms, making the (S)-forms more suitable for in vivo investigations [14, 32].

In complement to in vitro investigations, ex vivo biodistribution and metabolite analyses have been performed for the three families of tau PET tracers. All the tracers showed rapid brain uptake and clearance through the liver, kidney and intestine [18, 20, 21]. However, in contrast to the other tracers, radioactive metabolites of [¹¹C]PBB3 were found to enter the brain in a mouse model [20]. In addition, PBB3 is photoisomerized by fluorescent light, limiting the feasibility of in vitro experimentation and in vivo acquisitions with this tracer.

Direct comparison of tracers: There is a noticeable lack of head-to-head comparisons of the in vitro properties of tracers from different chemical families. To date, only one study compared the binding properties of [¹⁸F]AV-1451 and [¹¹C]PBB3 [33]. Using brain tissue from several tauopathies, the authors reported partially distinct binding distribution of the tracers, as well as distinct selectivity for diverse types of tau deposits, with the binding of [11C]PBB3 to lesions comprised of 4-repeat or 3-repeat tau isoforms higher than that of [¹⁸F]AV-1451. In another study comparing the binding properties of [³H]AV-1451 and [³H]THK523 (an antecessor of THK5117 and THK5351) Cai et al. [34] reported that the two tracers showed a high affinity for distinct binding sites on the NFTs. Further investigations showed that those binding sites were different again from the thioflavine-T site targeted by [³H]PIB. Lastly, another in vitro study comparing [¹⁸F]T808 (a benzimidazopyrimidine derivative from the same family as AV-1451)

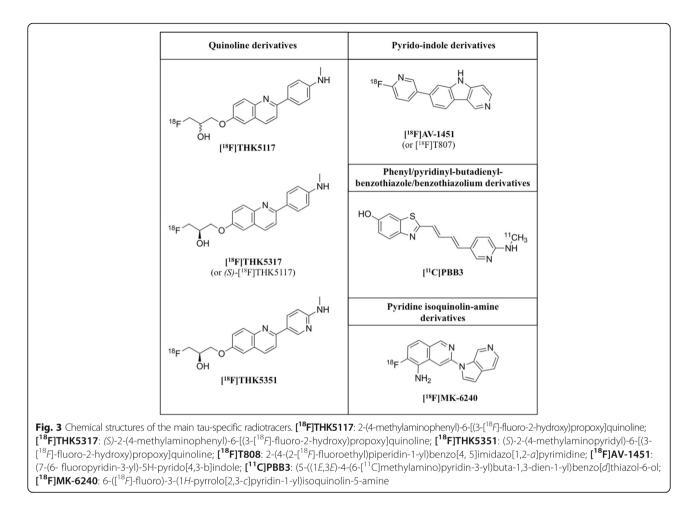

with THK5105 (another antecessor of THK5117, and THK5351) suggested that the two tracers exhibited affinity to similar brain regions [29]. However, the binding properties of THK5117 and THK5351 have not yet been compared to AV-1451 and PBB3 binding in the same sample. Testing each of these tracers within the same cases would greatly improve the field's knowledge regarding the affinity and specificity of tau tracers.

In vitro binding in different tauopathies: Studying the in vitro binding of available tau PET tracers in different non-AD tauopathies appears essential to our understanding of their specific targets in these diseases. This was investigated for PBB3 using autofluorescence binding studies, which showed specific binding to tau lesions in PSP, CBD and Pick's disease, as confirmed by AT8 tau immunostaining [28, 33]. Similar results have been observed for THK5351 in both CBD and PSP [35, 36]. In contrast, mixed findings have been reported on the binding of AV-1451 in non-AD. While specific binding was reported to be absent or minimal in CBD and PSP, as well as in Lewy body-related cases [31, 33, 37, 38], and multiple system atrophy [31, 37], results for cases with Pick's disease were conflicting: Marquié et al. [37] reported no specific binding of AV-1451, while Ono et al. [33] observed weak specific binding and Sander et al. [38] moderate specific binding in Pick's disease brain tissue. The latter study also showed specific binding in two cases with mutations of the MAPT gene (FTDP-17) that exhibited 4R tau deposits, suggesting that specific binding may not be limited to 3R + 4R deposits. Both Lowe et al. [31] and Sander et al. [38] agreed, however, that specific binding in non-AD pathology is, whenever observed, less prevalent than in AD pathology. In addition, good correspondence was reported between visual assessment of AV-1451 binding and tau immunostaining [31, 37], although no significant correlation was found between AV-1451 binding and AT8 staining on quantitative assessment unless all tauopathies were combined in the analysis [38]. This further illustrates that not only morphological but also isoform differences could affect the binding intensity of tau tracers [31].

In vitro binding to non-pathological features: Marquié et al. [37] reported off-target binding of AV-1451 in neuromelanin-containing cells from the substantia nigra of PSP cases. This was confirmed by Lowe et al. [31],

		PBB3	THK5117			THK5351	AV-1451	
Radiotracer		11C	cold	¹⁸ F	³ H	¹⁸ F	18F	зн
In vitro binding	Brain tissue	Kd ₁ = 2.5 [28] Bmax ₁ = 25nM [28] Kd ₂ = 100 [28] Bmax ₂ = 300nM [28]		Kd = 5.19 [15]; 11.5 [14] Bmax = 338 [15]	$ \begin{array}{llllllllllllllllllllllllllllllllllll$	Kd = 2.9 [26] Bmax = 368.3 [26]	15 ^f [22]	Kd = 1.4-3.72 ^c ; 0.63-1.70 ^d [23] Bmax = 15-62.5nM ^c ; 46.9-119.7nM ^d [23]
	Ÿ	Ki ₁ = 1.3 ^b ; 5.9 ^e [33] Ki ₂ = 23.5 ^b [33]					$K_{11} = 0.3^{b}$; 3.3 ^e [33] $K_{12} = 97.2^{b}$ [33]	
Ex vivo biodistribution LogP	LogP			2.32 [15]		1.5 [26]		1.67 [18]
	Uptake in mouse brain (2 min)			6.06%ID/g [15]		4.36%ID/g [26]	7.5%ID/g [29]	

tracer
БЦ
tau-specific
f the
properties o
Preclinical
-
Table

autoradiography. Aß beta-amyloid, Bmax receptor density, ID injected dose, Kd dissociation constant, Ki binding affinity, LogP partition coefficient. Ki and Kd values in nM and Bmax values in pmol/g (unless stated otherwise)

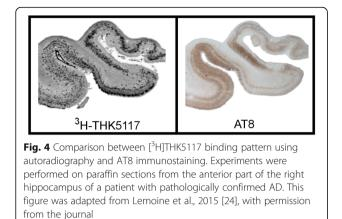

who more generally reported off-target binding in melanincontaining and vascular structures, as well as in the midbrain, meninges, scalp and basal ganglia in all cases, regardless of disease type. All structures reported to be specifically targeted by the tau tracers are summarized in Table 2.

Overall, while all the tracers discussed here show good affinity for tau, the type of tau deposits (conformation, maturation stage, what tau isoform, etc.) and their specific binding site(s) are not yet fully known. The reported off-target binding may also represent a major limitation for interpretation of signal detection in vivo.

Preclinical in vivo characterization in animal models using micro-PET imaging

PET imaging in animals has been used to investigate the in vivo pharmacokinetic properties of newly developed tau PET tracers in wild-type mice, rats and monkeys, and in various transgenic mouse models expressing human tau.

Wild-type animal models: Cerebral retention of tau tracers in wild-type mice was investigated using micro-

Table 2 Targets of the tau tracers

PET for all three families of tracers. All tracers showed rapid uptake and washout, indicating favorable pharmacokinetic properties [15, 18, 26, 28]. Because of its better binding properties and more rapid kinetics, the more recently developed [18F]THK5351 had a higher signalto-background ratio than [18F]THK5117 [26]. Of note, a recent micro-PET study in wild-type mice investigated the effect of chirality on the kinetic properties of [¹⁸F]THK5105 (antecessor tracer). The authors showed that while both enantiomers had similarly fast initial uptake, the (S)-form had a more rapid washout, and therefore more favorable kinetics, than the (R)-form [32]. Interestingly, the difference between enantiomeric forms was more prominent in vivo than in corresponding ex vivo studies, possibly because of the effects of anesthesia on metabolism, according to the authors.

Steady accumulation of [18F]AV-1451 in bone was reported, probably due to defluorination of the tracer [18]. Possible off-target binding of [¹⁸F]AV-1451 was also investigated in the Rhesus monkey, using self-blocking (preinjection of a high dose of unlabeled AV-1451 prior to injection of [¹⁸F]AV-1451) [23]. Although this animal model did not exhibit tau pathology, the authors observed a significant decrease with time in the retention of [¹⁸F]AV-1451 throughout the brain, reflecting offtarget binding of the tracer; further experiments suggested that this observation may have been due to binding to monoamine oxidase A (MAO-A). To further investigate in vivo the pharmacokinetic properties of these tracers in the presence of tau deposits, several studies have tracked the regional distribution and temporal evolution of tau pathology in small animal transgenic models expressing hyperphosphorylated tau.

Transgenic animal models: All of the discussed tau tracers have been investigated in distinct transgenic models. Micro-PET imaging was used to investigate the binding of

	PBB3	THK5117	THK5351	AV-1451
Binds to	NFTs [28] (ghost tangles and non-ghost tangles [33]); neuropil threads [28, 33]; neuritic plaques [28, 33] and primitive plaques [33]; dense core amyloid plaques and diffuse amyloid-beta deposits [33]; Pick bodies [28]; astrocytic plaques [28]; tau inclusions in PiD, PSP and CBD [28]	PHFs tau [125]; NFTs[15, 24, 125](both intracellular and extracellular and ghost tangles [125]); neuritic plaques [125]; argyrophilic grains [125]; argyrophilic threads [125]; globose tangles [125]	NFTs [26]; thread-like structures in the white matter [35]; tufted astrocytes [36]	PHFs tau [18, 31, 37];NFTs [23, 37] (both intracellular and extracellular [37], mature tangles [31] and ghost tangles [31, 33, 37]); neuritic plaques and primitive plaques [33] (to a limited extent); dense core amyloid plaques [33]; melanin-containing structures [31, 37]; lipofuscin-containing structures [31]; mineralized structures [31]; 3R + 4R tau deposits (much more than 3R or 4R [31]); MAO-A [23]
Does not bind to	Pretangles [33]	Pretangles [125]; alpha-synuclein lesions [125]; TDP-43 lesions [125]; Pick bodies [125]	Pretangles [125]	Pretangles [33]

CBD Corticobasal degeneration, MAO-A Monoamine oxidase A, NFT Neurofibrillary tangles, PHF Paired-helical filaments, PiD Pick's disease, PSP Progressive Supranuclear Palsy, R Repeats (of the microtubule binding domain), TDP-43 transactive-response DNA-binding protein 43

 $[^{11}C]$ PBB3 in the PS19 transgenic mouse model (expressing 4R tau pathology) [28], and the binding of $[^{18}F]$ THK5117 in two other mouse models with MAPT mutations: P301S (Tau-P301S) and biGT (bigenic GSK-3 β x Tau-P301L) [39]. Both studies reported higher tracer uptake in transgenic mice than in wild-type mice, with in vivo retention significantly correlating with the corresponding in vitro patterns on autoradiography and AT8 immunostaining. In contrast, when $[^{18}F]$ AV-1451 retention was investigated using in vivo micro-PET in the APPSWE-Tau transgenic mice (carrying the human P301L tau mutation), cerebral retention was similar to that in wild-type mice [18], suggesting that these tracers do not bind to the tau aggregates present in these models.

One major drawback with these investigations is that different tracers were tested using different transgenic models, which precludes the comparison of the different studies and tracers. Additional limitations are inherent in the use of animal models per se. For instance, [18F]AV-1451 did not show significant retention when investigated in APPSWE-Tau mice [18]. Similar findings were reported for $[^{18}F]T808$ in another transgenic mouse model of tau, also expressing P301L [29]. It was previously reported that the P301L mutation in transgenic mice only affects the 4R (and not the 3R) isoform of tau, and that the tau deposits in this model look structurally different from those in human AD pathology [40]. In addition, differences in post-translational modifications are likely to occur between mice and humans. The absence of [¹⁸F]AV-1451 binding in the APPSWE-Tau mouse model was thus probably due to its low affinity for 4R isoforms, and/or the mouse model not being suitable for investigating tau PET tracer binding in human tauopathies. Future in vitro studies investigating the type of tau deposits targeted by each tracer would greatly aid in the selection of mouse models appropriate for comparison of in vivo binding of the different tracers.

In vivo kinetic modeling in humans

In vivo kinetic modeling studies have been performed with tau PET tracers in humans, with the aim of determining an optimal method for quantifying tau retention. Because of the discernable interest in the clinical applicability of tau PET imaging, there is a need for quantification methods that can be easily transposed to the clinic. Though in vivo kinetic models using arterial sampling are the "gold standard" for accurate quantification of the pharmacokinetic properties of PET tracers, several studies have tested lessinvasive quantification methods (i.e. without arterial sampling), using reference tissue models, more suited for use in clinical settings. In this respect, studies have also looked to validate semi-quantitative approaches such as the use of standardized uptake value ratio (SUVR), and to determine the optimal time interval for quantification. Kinetic modeling in humans has been studied for all tracers (including the (*S*)-form of [¹⁸F]THK5117: [¹⁸F]THK5317, but not the racemic form) [41–46], and arterial sampling has also been used for all of them [43, 44, 46–48], except [¹⁸F]THK5351. These studies aimed at validating the optimum late-phase SUVR interval so as to quantify tracer retention. Cerebellar regions were selected as the reference tissue in all reference-tissue models because they are relatively spared from tau deposits in AD until late in the disease course [2]. Details of the findings are summarized in Table 3. An additional study reported the early-phase SUVR interval of [¹⁸F]THK5317 as a suitable proxy for brain perfusion [49].

The plasma-input Logan model was found to be suitable for determining retention of both [18F]AV-1451 and [¹⁸F]THK5317 [43, 44, 47]. The two-tissue compartment model (2TCM) was also reported as suitable in some studies [43, 44]. However, after testing different plasmainput compartment models, only dual-input models that took brain metabolite activity into account were found to be suitable for accurate quantification of [¹¹C]PBB3 [46]. The reference-tissue model showing the best correlation with the output from plasma-input models for [¹⁸F]AV-1451 and [¹⁸F]THK5317 was the reference Logan model [44, 47]. For [¹¹C]PBB3, despite the presence of radiolabelled metabolites capable of crossing the blood brain barrier, the multilinear reference tissue model (MRTMo) showed good correlation with the dual-input model [46]. Finally, different studies for every PET tracer investigated SUVR quantification. While there were some reservations about its use with [¹⁸F]AV-1451 because of nonlinear associations between SUVR values and reference-tissue model-derived parameters with this tracer [41], a recent study reported good correlation between SUVR over 80-100 min (the optimal time-window for all other studies) and plasma-input kinetic model-derived parameters [48].

Overall, the possibility of using, for all tracers, referencetissue models and SUVR values as suitable measurements of in vivo binding is of great value for future applicability in clinical settings.

Other tau-specific tracers under preclinical evaluation

Additional tracers that appeared to be promising candidates for targeting tau deposits using PET include benzimidazole (lansoprazole and astemizole) [50], BF-126 or quinolone derivatives (BF-158 and BF-170) [51]. Recent in vitro experiments using the novel pyridine isoquinoline amine derivative MK-6240, released by Merck laboratories, have shown high affinity for NFTs, poor binding to Aβ plaques, and good grey matter/white matter binding ratios in autoradiography studies [23, 52]. Comparison with [³H]AV-1451 in autoradiography studies showed that

Tracer	Publication	Population	Arterial sampling	Plasma-input kinetic model	Reference tissue models	Optimal time-interval for SUVR	Reference region
[¹⁸ F]AV-1451	Wooten et al., 2016 [43]	4 CN, 3 TBI, 2 MCI due to AD	Yes	1⊺CM, 2TCM, plasma-input Logan, Multilinear Analysis 1	Reference Logan	80–100 min	Cerebellum (excluding the vermis)
	Hahn et al., 2016 [47]	4 CN, 6 AD, 3 PSP, 2 CBS	Yes	1TCM, 2TCM, 3TCM, plasma-input Logan*	SRTM2, reference Logan*	80–100 min	Cerebellar cortex (excluding the vermis)
	Shcherbinin et al., 2016 [42]	4 young CN, 5 elderly CN, 5 MCI 5 AD dementia	°Z	1	reference Logan	80–100 min	Cerebellar crus
	Baker et al., 2016 [41]	5 young CN, 23 elderly CN, 15 AD dementia	No	·	SRTM, SRTM2, reference Logan	80–100 min	Cerebellar cortex
	Barret et al., 2016 [48]	4 young CN, 4 elderly CN, 8 AD dementia	Yes	1TCM, 2TCM, plasma-input Logan	SRTM, reference Logan	80–100 min	Cerebellar cortex
[¹⁸ F]ТНК5317 ((S)-[¹⁸ F] ТНК5117)	Jonasson et al., 2016 [44]	4 MCI, 5 AD	Yes	1TCM, 2TCM*, plasma-input Logan	SRTM, reference Logan*	only interval tested: 70–90 min	Cerebellar cortex
	Betthauser et al., 2016 [70]	14 elderly individuals (ranging from CN to AD dementia)	N		SRTM, MRTM ₂ *, reference Logan	30–50 min	Cerebellar cortex
[¹⁸ F]THK-5351	Lockhart et al., 2016 [45]	6 CN, 10 AD dementia	No	ı	SRTM, reference Logan	40-60 min	Cerebellar cortex
	Betthauser et al., 2016 [70]	24 elderly individuals (ranging from CN to AD dementia)	ON		SRTM, MRTM ₂ *, reference Logan	30–50 min	Cerebellar cortex
[¹¹ C]PBB3	Kimura et al., 2015 [46]	7 CN, 7 AD dementia	Yes	Single-input models, Dual-input models (taking metabolites' activity into account)	MRTM ₀	30–50 min	Cerebellar cortex

Table 3 Summary of in vivo kinetic properties of tau tracers

All plasma-input and/or reference tissue models investigated in each study have been tabulated. Models that were described as "suitable" (i.e. for reference tissue models, those in which the reference-tissue model results agreed well with the plasma-input model results) are indicated in bold font. Plasmasinput and reference tissue models that were identified a best or most suitable are labelled with an asterisk (*). AD Alzheimer's disease, CBS corticobasal syndrome, CN cognitively normal, GM grey matter, MCI mild cognitive impairment, MRTM₀, MRTM₂ multilinear reference tissue models, PSP progressive supranuclear palsy, SRTM simplified reference tissue model, SUVR standard uptake value ratio, TBI traumatic brain injury, TCM tissue compartment model

[³H]MK-6240 provided greater contrast in binding between the hippocampus and subcortical regions and no off-target binding, and suggested that MK-6240 and AV-1451 might be competing for the same binding site. In vivo PET studies in the Rhesus monkey reported that [¹⁸F]MK-6240 displayed both rapid brain uptake and washout, indicating favorable tracer kinetics, and was also distributed homogeneously because of the negligible amount of tau in the Rhesus monkey brain [23, 52]. Further in vivo studies using self-blocking in the Rhesus monkey confirmed the absence of off-target binding in all brain regions for [¹⁸F]MK-6240, contrarily to [¹⁸F]AV-1451 [23]. Further investigation of these tracers in various tauopathies is needed, both in vivo and in vitro.

In vivo assessment of tau using PET

In vivo assessment in cognitively normal individuals

In order to assess the specificity of tau radiotracers in vivo, PET studies have investigated their retention pattern in healthy subjects. Tau PET studies in cognitively normal (CN) elderly individuals using $[^{18}F]$ THK tracers have shown that cortical retention, although above reference levels, was relatively low and mainly confined to the medial aspect of the temporal lobe [45, 53]. Similar cortical findings were obtained using $[^{18}F]$ AV-1451, with all studies conducted thus far showing some degree of retention located within temporal regions [54–65].

In all these studies, however, locally high tracer retention was seen in a number of cerebral regions in CN subjects, both elderly and young, which seems to be off-target binding. For instance, studies have shown extensive in vivo binding of [18F]AV-1451 and [18F]THK tracers in the midbrain and basal ganglia, and of [¹⁸F]AV-1451, but not for [¹⁸F]THK5351, in the choroid plexus of CN subjects [26, 45, 53, 61]. As reported in in vitro studies (see above), this is likely to reflect off-target binding to various entities such as MAO-A [23], or pigmented or mineralizad vascular structures [31, 37]. In addition, high subcortical retention in the white matter was noted with [¹⁸F]THK5117, probably as a result of nonspecific binding to β -sheet structures present in myelin basic proteins [30]. This was greatly diminished, however, with the (S)-form of the tracer, [¹⁸F]THK5317, and with the more recently developed [¹⁸F]THK5351 [26, 53]. Lastly, high retention of [¹¹C]PBB3 was reported in the dural venous sinuses of CN subjects [28]; it is not yet clear, however, whether this reflects off-target binding.

In vivo assessment in Alzheimer's disease

Several clinical stages have been defined in AD, including preclinical, symptomatic pre-dementia (prodromal), and dementia. With the development of molecular imaging, specific diagnostic criteria integrating amyloid PET imaging have been recently proposed to better define these stages [66, 67]. It seems, however, that amyloid PET imaging alone does not discriminate well between symptomatic (prodromal and demented) stages of AD. There is thus a strong interest in investigating the regional retention of tau PET tracer in vivo at different stages of the pathology.

In patients with Alzheimer's disease dementia: A fast growing number of in vivo studies aimed to assess the retention pattern of tau PET tracers in patients with a diagnosis of probable AD, in comparison to CN individuals. Most of the published studies in humans have thus far focused on the THK tracers or [¹⁸F]AV-1451; one study compared the in vivo retention of the radiotracer [¹¹C]PBB3, however, in three patients with AD dementia and three CN subjects [28], reporting higher tracer accumulation in patients compared to controls in several brain areas, predominantly medial temporal regions.

The first THK radiotracers developed (the racemic forms of [¹⁸F]THK523, [¹⁸F]THK5105, and [¹⁸F]THK5117) showed important limitations, such as substantial overlap between clinical groups [68, 69] or high retention in white matter [30, 68, 69], which precluded simple visual assessment and prevented their future use in clinical settings. So far, the most promising radiotracers from this family appear to be [18F]THK5317 and [18F]THK5351. In vivo studies in AD dementia patients using these tracers have shown cortical uptake matching the distribution of tau deposits reported from histopathological studies, with retention in the inferior temporal region providing the best discrimination between patients and CN subjects [26, 53]. ^{[18}F]THK5351, however, has more favorable pharmacokinetics, less white matter binding, and a higher target-toreference signal than [18F]THK5317 [70]. Other groups using [¹⁸F]AV-1451 in vivo substantiated these findings by reporting good discrimination between AD dementia patients and CN subjects, with greater cortical retention in patients, mostly within the temporal cortex [22, 45, 56, 59, 61]. The pattern of cortical retention in patients was again in agreement with the expected pattern of tau deposition in AD. Across studies, retention was predominant in the temporal cortex, with the inferior temporal gyrus appearing to be the best region for discriminating between AD dementia patients and CN subjects (Table 4).

There is also an interest in the relationship between the patterns of tau deposition assessed in vivo and the symptomatology of clinical variants of sporadic AD, such as posterior cortical atrophy, logopenic variant of primary progressive aphasia, or behavioral/dysexecutive variant. Pathological studies have indicated that while these atypical forms share the pathological hallmarks of AD, they present with distinct neurodegenerative patterns, matching the symptomatology [71, 72]. Case series describing the retention of [¹⁸F]AV-1451 in vivo in posterior cortical atrophy, logopenic variant of primary progressive aphasia,

		ΖĴ	Q (L)	CN AD Neocortex/ (n) (n) Isocortical	Hippocampus	Hippocampus Parahippocampal Inferior temporal Superior gyrus gyrus	Inferior temporal gyrus		Lateral occipital Posterior Parietal Anterior lobe cingulate cortex cingulate	Posterior cingulate	Parietal cortex	Posterior Parietal Anterior Putamer cingulate cortex cingulate striatum	Putamen/ striatum
[¹⁸ F]T807	Johnson et al., 2016 [59]	56	9		NS	+	+			+			
	Cho et al., 2016 [57]	20	20	+	+	+	+	+	Ø	+	+	+	NS
[¹⁸ F]THK5117	Harada et al., 2015 [30]	00	Ø	+	NS	+	+	+	NS	+	+	NS	NS
[¹⁸ FJTHK5317	data from Chiotis et al. 2016 [53]	6	0	+	NS	+	+	NS	+	+	+	NS	NS
[¹⁸ F]THK5351	Lockhart et al., 6 2016 [45]	9	10		NS	NS	+		ø	+	+	NS	NS

	ð	
-	₫	
	stud	
	OSS	
	H	
	acros	
_	0	
	2	
	<u>ـــ</u>	
	8	
_		
	<u> </u>	
	ß	
	tier	
	õ	
(
-		
	⊲ ⊂	
	ee	
	twe	
	E C	
_	e Q	
	ŝ	
	Sec	
	ere	
5.1	Ĕ	
-	5	
	Q	
	DC	
	b	2
	$\stackrel{\smile}{\scriptstyle \leftarrow}$	ĺ
	Ē	
	ß	
	╞	
		2
•	5	2
	ğ)
	⋸	
	≶	
_		
	S	
	ğ	
	20)
	~	
	ē	
-	õ	
	e L	
(Cerebral	
Ì	ble 4	
	a,	
1	ž	

+ indicates that a significant difference between groups was reported; grey empty cells correspond to cerebral regions that were not reported in the publication a: a significant difference was found when the whole occipital cortex was assessed. AD Alzheimer's disease, CN cognitively normal, NS not significant

and a behavioral variant of AD [61, 73, 74] as well as in one non-amnestic AD patient [61], have reported a neuroanatomical correspondence between the retention of the tracer and the clinical presentation for all variants, with [¹⁸F]AV-1451 retention most prominent in the clinically affected regions.

In prodromal Alzheimer's disease and mild cognitive impairment: Beyond the ability to discriminate AD dementia patients from CN subjects, a major challenge for tau radiotracers is their efficacy as early biomarkers, that is, their use as a sensitive tool for detecting early stages of AD tau pathology. In a recent study using [¹⁸F]THK5317, the authors reported that not only patients with AD dementia but also prodromal AD patients (patients with mild cognitive impairment -MCI - and positive A_β PET) had significantly greater cortical retention than CN subjects [53]. There was however no statistical difference between prodromal AD and AD dementia patients in this sample, although a greater proportion of patients with AD dementia showed high [¹⁸F]THK5317 retention in cerebral regions that are expected to be affected by tau pathology only late in the disease course. Other studies have reported that [¹⁸F]AV-1451 retention best discriminated MCI patients from CN subjects in mesial temporal regions (parahippocampal cortex, and entorhinal cortex) [56, 59]. As for the hippocampus, interestingly, some authors reported significant group differences [56] while others did not [59]. This discrepancy was probably due to differences between the studies in quantification methods and the studied populations: other than the differences in recruitment criteria, not all MCI patients in these two studies were amyloid positive (77 and 67%, respectively), meaning that a significant proportion were unlikely to be at an early stage of AD. In addition to these findings, Pontecorvo et al. [75] reported that younger AD patients (i.e. under 75) had greater [¹⁸F]AV-1451 cortical retention than older AD patients, and Cho et al. [57] reported that patients with early-onset AD (i.e. < 65 years) had greater $[^{18}F]AV$ -1451 cortical retention than patients with late-onset AD, as described in *post-mortem* histopathology studies on NFTs and neuritic plaques [76]. Of note, the same off-target binding reported in CN subjects was also observed in AD patients for all tracers [26, 28, 53, 61].

Relationship between the retention of the tracers and clinical impairment: Several studies using [¹⁸F]AV-1451 or THK radiotracers have started investigating the relationship between the regional tracer retention and concomitant cognitive performance in AD patients. They have reported a significant negative relationship between global cortical tracer retention and global cognitive status [56, 68], and also between retention in the temporal cortex and global cognition [30, 59, 77]. One longitudinal study also reported a significant positive

relationship between increased [¹⁸F]THK5117 retention in the temporal cortex and cognitive decline [78]. Retention in the temporal cortex was also found to correlate with memory impairment in AD patients (across both prodromal and dementia stages) [57, 77]. Specifically, it appears that worse performance on domain-specific tests was associated with greater retention in key regions implicated in the involved cognitive domain [56, 61].

In preclinical Alzheimer's disease: Conceptual and biomarker advances over the past decade have led to the identification of a preclinical phase of AD, recently formalized by new diagnostic criteria that integrate biomarkers for brain amyloidosis (i.e. CSF A β_{42} and A β PET) and neurodegeneration (CSF tau, regional atrophy, and [¹⁸F]fluorodeoxyglucose ([¹⁸F]FDG) PET) [66, 67, 79, 80]. Though these criteria for preclinical AD have not been formally applied in all studies that have thus far used tau PET imaging to investigate CN older adults, Aβ-negative subjects had only localized increases in medial temporal lobe retention, while A β -positive subjects, believed to be within the AD preclinical pathway, showed more extensive tracer retention, including in AD signature regions [54, 64]. Comparison between A β -positive and A β negative subjects, however, showed no group differences in hippocampal retention [64]. A further study involving sub-classification of subjects into preclinical stage 1 (Aβpositive, neurodegeneration-negative) and preclinical stage 2 (both $A\beta$ - and neurodegeneration-positive) showed higher [¹⁸F]AV-1451 retention in medial temporal regions at both stages 1 and 2, relative to $A\beta$ -negative and neurodegeneration-negative subjects (stage 0), and higher levels in the inferior temporal gyrus at stage 2, relative to stages 0-1 [60].

Of note, a highly interesting population to study preclinical stages of AD in is presymptomatic individuals carrying mutations involved in autosomal dominant AD. These individuals have been the focus of many research groups over the past years, as they will eventually develop AD, and thus offer the opportunity to assess in vivo the progression of pathological features before the onset of symptoms [81, 82]. There are to date, however, no published reports on tau PET in presymptomatic cases of autosomal dominant AD.

In vivo assessment in non-AD proteinopathies

CBD and PSP, two diseases in the spectrum of frontotemporal lobar degeneration, which are characterized by atypical parkinsonism and substantial clinicopathological overlap [83, 84], have received increased attention with the emergence of tau PET imaging. Both diseases are characterized by the deposition of abnormally hyperphosphorylated tau, mostly 4R, in tubular or straight filaments, in contrast to the PHFs in AD. Moreover, the spatial distribution of tau deposits in these diseases is distinct from that seen in AD [85, 86]. High tau deposition (measured with [¹⁸F]AV-1451, [¹⁸F]THK5317 or [¹⁸F]THK5351 PET) was observed in patients with a clinical diagnosis of PSP, in areas expected based on the neuropathological literature: the basal ganglia, thalamus, dentate nucleus of the cerebellum, and midbrain [36, 53, 87–89]. The association between [¹⁸F]AV-1451 retention in the basal ganglia and clinical deterioration in these PSP patients was not consistently reported. Concordance with pathological patterns of tau deposition was also found in patients with CBD: case-reports of A β -negative patients with clinical diagnoses in the CBD spectrum revealed increased tau deposition, as measured by [¹¹C]PBB3, [¹⁸F]THK5317 and [¹⁸F]THK5351, predominantly in white matter and the basal ganglia, but also in other cortical areas [28, 35, 53].

Dementia with Lewy bodies and Parkinson's disease are characterized by the presence of α -synuclein aggregates, although the presence of tau deposits similar to those in AD pathology are also commonly found [90–92]. [¹⁸F]AV-1451 retention in patients with dementia with Lewy bodies and Parkinson's disease-related cognitive impairment, but not in cognitively unimpaired Parkinson's disease patients, was found to be higher than in controls, although greatly variable [93]; the [¹⁸F]AV-1451 retention was negatively related to global cognitive function but not to the concomitant $A\beta$ load. Another study comparing patients with dementia with Lewy bodies and patients with AD dementia reported a much lower cerebral retention of [¹⁸F]AV-1451 in AD, and revealed that the retention in the medial temporal lobe could discriminate between the two disease groups [94]. Though further studies are required, and while keeping in mind that the clinical distinction between dementia with Lewy bodies and AD can be challenging, these findings highlight the potential utility of tau imaging in the context of differential diagnosis.

Following a different approach, Hansen et al. and Cho et al. [88, 95] took advantage of the reported off-target binding of [¹⁸F]AV-1451 to neuromelanin [37], and aimed at imaging the loss of dopaminergic neurons in the substantia nigra of patients with Parkinson's disease [88, 95]. Lower [¹⁸F]AV-1451 nigral retention was observed in patients with Parkinson's disease, in comparison to a control group, although the overlap between patients and controls limits the clinical translation of the findings. Further, nigral retention in patients with Parkinson's disease did not correlate with dopamine transporter levels in the basal ganglia (measured by [¹²³I]FP-CIT single photon emission computed tomography), motor disability, age, or time since diagnosis.

In vivo retention of $[^{18}F]AV-1451$ was also assessed in cases carrying mutations of the MAPT gene: Bevan-Jones et al. [96] described, in a patient with familial frontotemporal dementia due to a MAPT mutation (MAPT 10 + 16C > T), a retention pattern in agreement with the

regional pattern of 4R tau pathology observed in the brain of the deceased father, carrier of the same mutation. Smith at al. [97] studied the in vivo retention of [¹⁸F]AV-1451 in three symptomatic patients (two with MCI, one demented) carrying a MAPT mutation (p. R406W); the latter mutation is pathologically characterized by the presence of cortical NFTs. Here again, the [¹⁸F]AV-1451 retention pattern was in agreement with reported post-mortem findings on tau deposits, showing involvement of temporal and frontal regions with sparing parietal and occipital lobes [98]. The authors suggested a progression pattern of tau in this mutation, although this requires further investigation in studies with a longitudinal design and larger sample sizes.

Taken together, these studies suggest that the developed tau PET tracers can image the expected regional distribution of tau pathology outside the AD spectrum, especially in tauopathies. This is, however, at odds with in vitro findings mentioned earlier, which suggests that [¹⁸F]AV-1451 might not bind substantially to, or might bind only to a small fraction of, the 4R tau burden [31, 37].

In vivo assessment in suspected non-AD pathophysiology

Operationalization of the National Institute on Aging-Alzheimer's Association (NIA-AA) criteria for preclinical AD [79] led to the identification of Aβ-negative CN individuals with positive neuronal injury biomarkers [99]. Believed to represent non-AD etiologies, this group has been labeled "suspected non-AD pathophysiology" (SNAP). SNAP is thought to represent the in vivo equivalent of the recently described "primary age-related tauopathy" (PART), a concept currently under debate [100], introduced to describe the frequent observation in autopsy studies of focal NFTs pathology, despite the absence or minimal presence of A β plaques [101]. Several investigations using tau PET have made reference to SNAP as a possible explanation for the high percentage of Aβnegative cases in CN individuals with an estimated Braak stage of I-II [56] and for focally elevated cortical [¹⁸F]AV-1451 retention [57, 63]. Additional studies have described cases possibly representative of PART [62, 95], although these also raised the possibility that AD pathology might be masking PART in preclinical individuals, with A^β pathology below the detection threshold of A β PET imaging. Findings from the Harvard Aging Brain Study, however, do not support the hypothesis that SNAP is the in vivo counterpart of PART, as mean retention of [18F]AV-1451 within the medial temporal lobe among SNAP individuals was almost identical to that seen in stage 0 subjects (CN, A β - and neurodegeneration-negative) and lower than levels in subjects at preclinical stages 1-2 [60]. Importantly, this study highlights discordance between tau PET and neurodegenerative biomarkers used to define SNAP (i.e. hippocampal volume and [¹⁸F]FDG PET), a finding that carries implications for staging criteria for both SNAP and preclinical AD.

Staging based on tau PET

To date, three cross-sectional studies have attempted to explore the spreading pattern of [¹⁸F]AV-1451 tau PET retention while translating the post-mortem staging system of tau pathology in AD from Braak and Braak [2] to in vivo staging models [54, 56, 62]. Secondary aims of these studies included exploring the relationship between these estimated in vivo Braak stages, other biomarkers (including amyloid PET and grey matter changes), and cognition.

All three studies included both CN and cognitively impaired individuals and employed either classification models or thresholds for classifying individuals with abnormal [¹⁸F]AV-1451 tau PET retention in selected regions of interest (ROIs). Measurement of the prevalence of abnormal [¹⁸F]AV-1451 retention (defined as [¹⁸F]AV-1451 positivity) in these ROIs indicated that the medial temporal lobe was the region most prominently affected across participants, followed by the adjacent temporal neocortex, the neocortical association areas and, the primary cortices [56], consistent with the stereotypical progression of tau pathology described by post-mortem studies [102]. Based on ¹⁸F]AV-1451 positivity in the selected ROIs, the authors assigned theoretical Braak stages to the participants. According to that staging, the majority of symptomatic individuals with a positive AB PET scan (AB-positive MCI or AD patients) were classified as Braak stage V-VI [54, 56, 62]. Surprisingly, however, a relatively large number of Aβpositive MCI patients were classified as Braak stage 0 in one study [62]. Of note, not all patients could be staged in the theoretical models [56, 62], as also occurs with neuropathological evidence [2], and these were classified as "variants"; most variants were A β -positive [62]. Taking into account both CN and cognitively impaired individuals, the estimated Braak stage was associated with cognitive performance [56, 62]. Moreover, in a large group of young and elderly CN subjects, [¹⁸F]AV-1451 retention in ROIs created to match the neuropathological "Braak" stages was related to poorer cross-sectional memory and global cognitive performance, as well as to retrospective longitudinal cognitive decline [54].

The generalizability of these results is subject to important limitations, however. Firstly, all observations were based on cross-sectional data used to describe a longitudinal process. Secondly, the methods used to define the thresholds for tau positivity varied among the studies, and were data-driven, based on a limited number of control individuals from the same study: thus, threshold calculations require validation in separate cohorts. Thirdly, the low spatial resolution of PET and the off-target binding of [¹⁸F]AV-1451 could limit accurate staging of the hippocampal formation. Lastly, the

classification of a large number of symptomatic individuals with a positive A β PET scan to Braak stage 0 [62] raises questions about either the accuracy of clinical assessment or the in vivo translation of the neuropathological staging scheme.

Relation of tau PET to other biomarkers and apolipoprotein E

The time course of tau aggregation and its dynamic relationship to other pathophysiological features in the various tauopathies remain unclear. The theoretical models of disease progression including tau pathology were so far restricted to CSF-based measures of tau [103]. With the availability of tau PET tracers, several studies have started to investigate the relationship between regional tracer retention and other biomarkers in their population sample. Because several studies have combined CN subjects with patients in their analyses, sometimes limiting interpretation of the results, we have limited this discussion mainly to findings for patients alone or CN subjects alone.

Amyloid PET

Studies in AD dementia patients have shown differences in the topographical retention of tau and $A\beta$ tracers: in contrast to [11C]PIB, which had widespread cortical retention, the retention of THK tracers was more focal, predominantly within the temporal lobe (Fig. 5) [53, 104]. Other studies involving atypical variants of AD have also contrasted the focal cortical retention observed with [18F]AV-1451 to the more widespread and diffuse retention of [¹¹C]PIB [61, 73, 74]. Other than these topographical differences, while no association was found between the cortical retention of [18F]THK5117 and [11C]PIB in AD dementia patients [104], positive correlations have been reported between local [18F]THK5317 and ^{[11}C]PIB retention in prodromal AD and AD dementia patients [53], as well as between temporal [¹⁸F]AV-1451 and global cortical [¹¹C]PIB retentions in patients with MCI or AD dementia [59], suggesting the possible temporal proximity of the build-up of these two pathological processes.

[¹⁸F]FDG PET

Initial studies have reported a close correspondence between the selective retention pattern of [¹⁸F]AV-1451 PET and the pattern of hypometabolism with [¹⁸F]FDG PET in case series of patients with variants of AD (Fig. 5) [61, 73, 74]. Group level analysis in prodromal AD and AD dementia patients has revealed similar findings [105]; [¹⁸F]FDG uptake and [¹⁸F]THK5317 retention appear to be negatively correlated, primarily in frontal areas [53]. Interestingly, exploratory work on the same sample has suggested that [¹⁸F]FDG might play a mediating role in

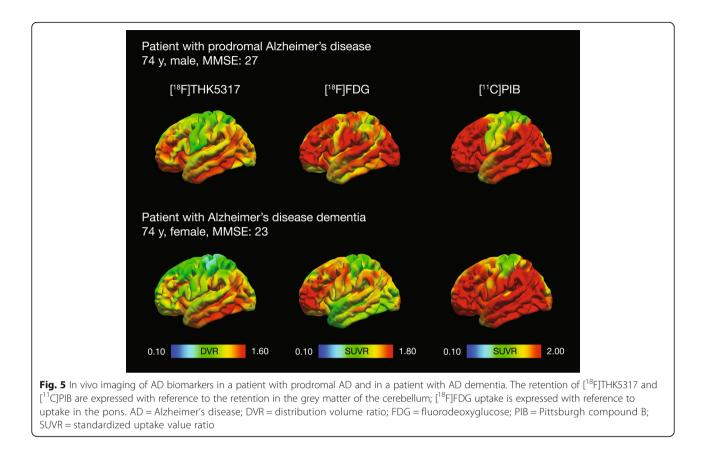

the association between tau pathology and cognitive decline in AD [77]. In addition, one study using [¹⁸F]AV-1451, [¹⁸F]FDG and [¹¹C]PIB PET in AD patients suggested an interactive downstream effect of regional tau and A β on metabolism in the parietal lobe [105]. The small sample size, however, precludes any strong conclusions.

Structural measures

The in vivo relationship between [¹⁸F]AV-1451 retention and grey matter intensity measured by structural magnetic resonance imaging (MRI) was analyzed in a sample of CN subjects. A negative correlation was found, using both local (medial temporal lobe, cingulate) and distributed (widespread cortical regions) approaches [63]. Interestingly, a study by Wang et al. [64] reported that $A\beta$ status appeared to affect the association between [¹⁸F]AV-1451 retention and cerebral volume; only Aβ-positive participants (CN subjects and AD patients) showed a significant association between tau imaging and volume loss. This suggests that the relationship between tau deposition and neuronal loss will only be observed in a pathological context, and highlights the importance of discriminating between CN subjects who are likely to be at a preclinical stage of AD, and those who are not.

Cerebrospinal fluid measures

Until recently, the only way to obtain information on tau protein in vivo was to use CSF sampling. A large number of studies have investigated the progression of CSF tau biomarkers in AD, showing a relationship between tau levels and the rate of cognitive decline [106]. Longitudinal studies on autosomal dominant AD reported that elevated CSF tau could be measured decades before the onset of symptoms [107]. The same research group also reported an unexpected finding that CSF tau level declined slightly at symptomatic stages in their studied population. Because of discrepancies reported in AB measurement between CSF sampling and PET imaging [108], a comparison of CSF tau levels with the newly developed tau tracers is thus of great interest. In a study of CN subjects only, significant associations were found between both CSF total and phosphorylated tau and [¹⁸F]AV-1451 retention in the temporal cortex [109]. Retention in other regions was associated with phosphorylated tau only. Conversely, another study reported no significant associations between either total or phosphorylated CSF tau and [18F]AV-1451 retention in the inferior temporal lobe in CN subjects [58]. However, significant positive associations were found when AD dementia patients were included in the analyses (in combination with CN subjects) [55, 58]. This calls for future,

larger studies in patients. Of note, Chhatwal et al. [109] also reported that lower CSF $A\beta_{42}$ in their CN subjects correlated with higher [¹⁸F]AV-1451 retention in neocortical but not limbic regions of the temporal lobe.

Apolipoprotein E

The apolipoprotein E (ApoE) ϵ 4 allele is a well-known risk factor for developing AD. Preliminary findings on the relationship between the retention of tau tracers and ApoE ϵ 4 status are rather discordant. In one study of AD patients, ApoE ϵ 4 carriage was associated with [¹⁸F]AV-1451 retention in temporal and parietal areas, after controlling for global A β levels [61]. While this is consistent with findings from Cho et al. [57], which showed that the frequency of the ApoE ϵ 4 allele was associated with higher [¹⁸F]AV-1451 retention in medial temporal regions in MCI and AD dementia patients, another study of MCI and AD dementia patients did not find an association between ApoE ϵ 4 carrier status and [¹⁸F]AV-1451 retention [59].

Assessment of tau deposition in vivo in multimodal paradigm has raised great expectations for the understanding of the role of tau with relation to other pathological features. While preliminary, these promising studies indicate the first steps toward that goal and lay the groundwork for the testing of additional hypotheses relating to how the combination of tau imaging with other existing biomarkers may help increase diagnostic accuracy. One apparent limitation of these studies investigating the relationship between tau PET and other biomarkers, however, is that they are based on crosssectional data, which limits interpretation of how these relationships may evolve over time.

Post-mortem/ante-mortem comparison in humans

To date, five studies comparing ante-mortem tau tracer binding results with post-mortem findings have been performed in humans. All used [18F]AV-1451 in patients with non-AD pathology [97, 110-113]. In their study, Marquié et al. [111] compared the regional in vivo ante-mortem binding of [¹⁸F]AV-1451, its *post-mortem* binding on autoradiography, and tau immunostaining in three cases with 4R tau aggregates: two patients with pathologically confirmed PSP, and one patient with a MAPT mutation (P301L) presenting with an unusual histopathological phenotype of abundant cortical and white matter small grain-like tau inclusions instead of the expected NFTs and neuritic processes. The authors reported no detectable binding of [¹⁸F]AV-1451 to tau inclusions in these three cases, however, and no significant correlations between in vivo and in vitro binding, despite in vivo signal in basal ganglia, midbrain, and some cortical regions. A similar observation was made by Smith et al. [113] in a case of PSP, where they found that the density of tau pathology

on immunostaining correlated with in vivo metabolism (measured with [¹⁸F]FDG PET) but not with in vivo [¹⁸F]AV-1451 binding. These findings suggest that the signal observed in vivo is more likely due to the presence of age-related tangles and off-target binding than to specific binding of the tracer to 4R tau aggregates. Of note, these observations regarding the MAPT mutation carrier also confirm the in vivo micro-PET findings mentioned earlier in the APPSWE-Tau transgenic mice model (carrying the human P301L tau mutation) [18].

Another case study on a MAPT mutation carrier did show good agreement between *ante-mortem* binding of $[^{18}F]AV-1451$ in PET and *post-mortem* tau immunohistochemistry results [97]. This case, however, carried a different MAPT mutation (R406W) with 3R + 4R tangles and neurites, rather similar to AD pathology. The region with the highest $[^{18}F]AV-1451$ retention in vivo in this case was the putamen. This region also exhibited dense tau pathology on *post-mortem* assessment, but less than in other regions such as the inferior temporal lobe, which reinforces the hypothesis of non-specific in vivo tracer binding in this region [97].

The two last studies comparing *ante-mortem* and *post-mortem* findings relied on single cases with a confirmed diagnosis of CBD (4R tau deposits) [110, 112]. Both studies reported a correlation between regional in vivo binding of $[^{18}F]AV$ -1451 and *post-mortem* tau immunostaining. However, Josephs et al. [110] reported minimal displaceable binding of $[^{18}F]AV$ -1451 on autoradiography in areas with dense 4R tau deposition (in agreement with other studies [31]), which contrasted with their in vivo observations in the same case. This again calls into question the binding properties of the tracer with respect to 4R tau pathology.

It appears, overall, that [¹⁸F]AV-1451 may not have enough affinity and therefore may be of limited utility for in vivo detection of tau aggregates in non-AD tauopathies. Further investigations in larger samples are required to confirm these findings.

Future directions

This review summarizes the recent literature on the currently most promising families of tracers for specifically targeting tau in vivo. Both preclinical and early in vivo PET findings are encouraging, showing good specificity for tau and regional distribution that matches the expected pattern of tau pathology. Further work, however, is required in order to fully explain the binding properties of the tau PET tracers, and eventually to better comprehend the role of tau deposition in vivo in the pathophysiology of AD and other non-AD tauopathies.

Further in vitro characterization is needed

The variety and complexity of tau deposits in the various tauopathies requires a great effort of characterization of tau

tracers. Evidence for the specific isoforms and structural conformations of tau to which the tracers bind remains scarce. Important studies have provided preliminary but crucial information about the in vitro binding of AV-1451 in different tauopathies, reporting more extensive binding in AD brain tissue than in tissue from other diseases such as CBD, PSP, or Pick's disease [31, 37]. These studies have also suggested that AV-1451 would not bind – or would bind to a limited extent only – to 4R tau deposits. Similar in vitro investigations are so far lacking for the other tau tracers. This matter requires further work in the near future so that a similar level of characterization is reached for all promising tracers with respect to their binding properties.

Similarly, we need to identify the binding sites of the tracers, along with the number of sites to which they bind. Studies have suggested multiple binding sites on tau for THK tracers, and already comparisons between tracers suggest that some target the same sites (AV-1451 and MK-6240) [23] while others do not (AV-1451 and PBB3) [33]. Future studies investigating the location and accessibility of the binding sites in different types of tau deposits will add information essential to our understanding of the tracers distribution patterns. Indeed, it is likely that the accessibility of a given tracer to its binding site(s) will be affected by the isoform and conformation of tau in the targeted deposit.

Different tracers for different diseases?

Because the different tracers come from distinct chemical families, they are likely to bind differently to tau deposits. While all tracers described in this review have good affinity to tangles and have shown a similar binding pattern in vitro and in vivo in the AD brain, which also resembles the pathological pattern described with immunostaining, discrepancies seem to exist between the tracers in their binding to tau deposits in non-AD cases. There is, however, very little in vitro evidence with regard to the binding of tau tracers in non-AD tauopathies, especially for THK tracers and PBB3, and, to date, no head-to-head comparisons between tracers (in the same patient populations), either in vitro or in vivo. This represents an important future challenge, as such results would provide much required understanding of tracers specificity, and would help determine whether some tracers may be more suitable for tracking tau deposition in some tauopathies than in others. In addition, new tracers currently under development or undergoing preclinical assessment may have advantages over those already described, such as lower off-target binding. Comparison between these candidates and other tau tracers will also be required.

Off-target binding

The off-target binding observed for all the tau tracers, both in vivo and in vitro, is a major issue. There is currently a great effort to try to define what this off-target may represent. The fact that some of the regions showing off-target binding in vivo are regions where specific binding would be expected in some tauopathies is of particular concern; this is the case, for instance, for the basal ganglia in CBD and PSP. Early evidence from in vitro work on AV-1451 has suggested that the signal observed in several brain regions could be due to binding to different features, such as pigmented and mineralized structures [31], MAO-A [23] but also MAO-B [114, 115]. Further work to resolve the question of this off-target binding is thus required.

The use of tau animal models

Transgenic mouse models of tau deposition offer the potential to assess the ability of tau tracers to track the temporal and regional deposition of tau. Based on the few in vivo micro-PET studies thus far performed, there is evidence that certain mouse models may not be suitable for investigating the binding of at least some of the tau tracers. Additional studies using various mouse models to assess in vivo binding will be of great interest, and are crucially needed for the future development and testing of novel antitau therapies.

Assessment of tau propagation in vivo

In parallel with in vitro characterization studies, the large body of work that became rapidly available on in vivo retention of tau tracers in humans has provided us with important insights into tau deposition. Studies have attempted to stage tau progression in vivo in AD patients by classifying individuals into PET-based Braak stages according to the retention pattern of tau PET tracer. Future studies using a longitudinal design as well as pathological confirmation will be necessary for validation of these in vivo staging models. In addition, tau PET imaging will likely prove of use in clarifying the role of tau pathology with respect to other AD biomarkers [103] and in the operationalization of novel classification schemes [116]. Increasing evidence from in vivo studies suggests that, while they do not share the same deposition patterns, PET-measured tau and amyloid deposition in AD are associated in various areas of the brain. This fits with the hypothesis of a dynamic interaction between tau and AB pathology. Again, the absence of longitudinal studies precludes us from drawing conclusions, but these findings already illustrate the potential of in vivo investigations to further our understanding the dynamic process of tau deposition and its interaction with other key actors in the disease. The emergence of longitudinal multimodal data in a near future

should allow to test how the combination of tau imaging with other existing biomarkers may help increase diagnostic accuracy.

As mentioned above, there has been great interest in recent decades in studying familial forms of AD, as these enable the investigation of biological mechanisms occurring in the disease course even before the onset of clinical symptoms. One case report [117] described a high in vivo retention of [¹⁸F]AV-1451 in a symptomatic carrier of a presenilin-1 mutation (Thr116Asn) [118]. While very little is known about this particular mutation and its underlying pathology, which precludes further conclusions, this result does offer potential for more investigations in familial AD, particularly future longitudinal assessments in patients in the presymptomatic stages; this would certainly allow the collection of valuable information on the role of tau in the disease course at the earliest stages.

The opportunity of assessing the pathophysiological role of tau in vivo in tauopathies other than AD has stirred great interest, and promising findings have emerged. While most come from case studies, one study on groups of patients illustrated for the first time the potential of regional measurement of [¹⁸F]AV-1451 retention to discriminate between two tau-related diseases (dementia with Lewy bodies and AD) [94]. Further replication studies in larger sample sizes are however needed. In vivo work in other diseases affected by tau, such as chronic traumatic encephalopathy, is also of interest, and preliminary reports have started to emerge [119, 120]. Assessment of the specificity of the tracers in other proteinopathies, such as TDP-43-related diseases, will also be of interest.

Because of the novelty of tau radiotracers, most of the work comparing their intra-individual *ante-mortem* and *post-mortem* binding has to date used animal models. Among the few reports on humans, discrepancies have been reported between the in vivo and in vitro binding of AV-1451 in cases with 4R tau deposits [110], highlighting the important questions of how different forms of tau may affect tracer binding, and how transposable in vitro observations are to in vivo PET. It is possible that dynamic processes occurring in vivo, which are not possible to assess in *post-mortem* tissue, may play a role. Future studies in pathologically confirmed cases investigating the correspondence between results from in vivo tau PET and *post-mortem* tau staining are imperative in order to shed more light on this matter.

In addition, there remain methodological concerns regarding quantification in the assessment of in vivo tau tracer retention in non-AD tauopathies. Specifically, while reference-tissue models have been shown to describe retention well over time for most tracers, reference region selection could be an issue, as the commonly used cerebellum can be affected by tau pathology in some non-AD tauopathies as well as in the later stages of AD [53]. This matter deserves more attention, especially when larger cohorts are studied. Harmonization of quantification methods across studies and possibly across tracers (as it is now happening for A β PET with centiloid scaling [121]), will also be required for better comparison of findings.

Tau PET versus tau CSF

Some studies, but not all, have reported an association between regional tau PET retention and CSF tau levels. Although exploratory, these findings seem to indicate that, as with A β biomarkers, CSF and PET-based measures of tau may result from the same pathological processes, but may not invariably mirror one another, instead providing complementary information. These investigations will need to be pursued in larger AD cohorts, and possibly with new CSF assays.

The use of tau PET in clinical trials

As a pathological hallmark in AD and other tauopathies, tau aggregates have been an attractive target for immunization therapy. In the absence of efficient treatments able to stop disease progression, and with the failure of several therapies aiming to reduce AB load, clinical trials focusing on the inhibition of tau aggregation have emerged [122]. While few results from such trials are as yet available, a recent phase III study testing the tau protein aggregation inhibitor Methylthioninium reported no benefit from the treatment in patients with mild to moderate AD [123]. Further results are however expected from ongoing phase II and III trials after promising early results [124], which will hopefully report positive effects of treatments. Along with this increasing interest to develop novel anti-tau therapies, there is a compelling need to incorporate tau PET imaging as a reliable outcome measure to evaluate drug efficacy. Therefore, as the field of tau PET imaging advances, tau PET will become important to evaluate the therapeutic effects of such drugs on tau burden in the brain, and will certainly be increasingly incorporated in future clinical trials.

Conclusions

In conclusion, the growing number of studies investigating tau PET has provided exciting and encouraging results on the usefulness of tau PET tracers in exploring tau pathology in various diseases. New paths are now becoming open to us, and more in-depth work is required to further our understanding of the role of tau in AD and other tauopathies.

Abbreviations

AD: Alzheimer's disease; ApoE: Apolipoprotein E; Aβ: Amyloid-beta; CBD: Corticobasal degeneration; CN: Cognitively normal; CSF: Cerebrospinal fluid; FDG: Fluorodeoxyglucose; MAO: Monoamine oxidase; MAPT: Microtubuleassociated protein tau; MCI: Mild cognitive impairment; MRI: Magnetic resonance imaging; NFTs: Neurofibrillary tangles; PART: Primary age-related tauopathy; PET: Positron emission tomography; PHFs: Paired-helical filaments; PIB: Pittsburgh compound B; PSP: Progressive supranuclear palsy; ROI: Region of interest; SNAP: Suspected non-AD pathophysiology; SUVR: Standard uptake value ratio

Acknowledgements

The authors wish to thank Dr. Rajnish Kumar for his help with the chemical structures and nomenclature of the tau radiotracers.

Funding

This study was financially supported by the Swedish Foundation for Strategic Research (SSF), the Swedish Research Council, the Foundation for Old Servants, the Swedish Brain Foundation, the Swedish Alzheimer's Foundation (Alzheimerfonden), Demensfonden, the Wenner-Gren Foundation and the EU FW7 large-scale integrating project INMiND (http://www.uni-muenster.de/INMiND).

Availability of data and materials

Data presented in Fig. 4 have been used in an earlier publication (Lemoine et al., 2015 [24]). Permission from the journal to use this illustration was obtained. All other tables and figures are original for this review.

Authors' contributions

LSA reviewed the literature, drafted and critically revised the manuscript; LL drafted and critically revised the manuscript; KC drafted and critically revised the manuscript; AL drafted and critically revised the manuscript; ERV drafted and critically revised the manuscript. All authors read and approved the final manuscript.

Competing interests

The authors declare no competing interests.

Consent for publication

Not applicable.

Ethics approval and consent to participate Not applicable.

Received: 30 November 2016 Accepted: 15 February 2017 Published online: 20 February 2017

References

- Williams DR. Tauopathies: classification and clinical update on neurodegenerative diseases associated with microtubule-associated protein tau. Intern Med J. 2006; 36(10):652–60.
- 2. Braak H, Braak E. Neuropathological stageing of Alzheimer-related changes. Acta Neuropathol. 1991;82(4):239–59.
- Sergeant N, Delacourte A, Buee L. Tau protein as a differential biomarker of tauopathies. Biochim Biophys Acta. 2005;1739(2–3):179–97.
- Niblock M, Gallo JM. Tau alternative splicing in familial and sporadic tauopathies. Biochem Soc Trans. 2012;40(4):677–80.
- Liu F, Gong CX. Tau exon 10 alternative splicing and tauopathies. Mol Neurodegener. 2008;3:8.
- Villemagne VL, Fodero-Tavoletti MT, Masters CL, Rowe CC. Tau imaging: early progress and future directions. Lancet Neurol. 2015;14(1):114–24.
- Halldin C, Gulyas B, Farde L. PET studies with carbon-11 radioligands in neuropsychopharmacological drug development. Curr Pharm Des. 2001; 7(18):1907–29.
- Laruelle M, Slifstein M, Huang Y. Relationships between radiotracer properties and image quality in molecular imaging of the brain with positron emission tomography. Mol Imaging Biol. 2003;5(6):363–75.
- Pike VW. PET radiotracers: crossing the blood-brain barrier and surviving metabolism. Trends Pharmacol Sci. 2009;30(8):431–40.
- 10. Shah M, Catafau AM. Molecular imaging insights into neurodegeneration: focus on Tau PET radiotracers. J nucl med. 2014;55(6):871–4.

- Agdeppa ED, Kepe V, Liu J, Flores-Torres S, Satyamurthy N, Petric A, Cole GM, Small GW, Huang SC, Barrio JR. Binding characteristics of radiofluorinated 6-dialkylamino-2-naphthylethylidene derivatives as positron emission tomography imaging probes for beta-amyloid plaques in Alzheimer's disease. J Neurosci. 2001;21(24):RC189.
- Thompson PW, Ye L, Morgenstern JL, Sue L, Beach TG, Judd DJ, Shipley NJ, Libri V, Lockhart A. Interaction of the amyloid imaging tracer FDDNP with hallmark Alzheimer's disease pathologies. J Neurochem. 2009;109(2):623–30.
- Fodero-Tavoletti MT, Okamura N, Furumoto S, Mulligan RS, Connor AR, McLean CA, Cao D, Rigopoulos A, Cartwright GA, O'Keefe G, et al. 18 F-THK523: a novel in vivo tau imaging ligand for Alzheimer's disease. Brain. 2011;134(Pt 4):1089–100.
- Tago T, Furumoto S, Okamura N, Harada R, Adachi H, Ishikawa Y, Yanai K, Iwata R, Kudo Y. Structure-Activity Relationship of 2-Arylquinolines as PET Imaging Tracers for Tau Pathology in Alzheimer Disease. J nucl med. 2016; 57(4):608–14.
- Okamura N, Furumoto S, Harada R, Tago T, Yoshikawa T, Fodero-Tavoletti M, Mulligan RS, Villemagne VL, Akatsu H, Yamamoto T, et al. Novel 18 F-labeled arylquinoline derivatives for noninvasive imaging of tau pathology in Alzheimer disease. J nucl med. 2013;54(8):1420–7.
- Stepanov V, Svedberg M, Jia Z, Krasikova R, Lemoine L, Okamura N, Furumoto S, Mitsios N, Mulder J, Langstrom B, et al. Development of [11C]/[3H]THK-5351

 a potential novel carbon-11 tau imaging PET radioligand. Nucl Med Biol. 2016;46:50–3.
- Holt DP, Ravert HT, Dannals RF. Synthesis and quality control of [(18) F]T807 for tau PET imaging. J Labelled Comp Radiopharm, 2016;59(10): 411–5.
- Xia CF, Arteaga J, Chen G, Gangadharmath U, Gomez LF, Kasi D, Lam C, Liang Q, Liu C, Mocharla VP, et al. [(18)F]T807, a novel tau positron emission tomography imaging agent for Alzheimer's disease. Alzheimers dement. 2013;9(6):666–76.
- Wang M, Gao M, Xu Z, Zheng QH. Synthesis of a PET tau tracer [(11)C]PBB3 for imaging of Alzheimer's disease. Bioorg Med Chem Lett. 2015;25(20): 4587–92.
- Hashimoto H, Kawamura K, Igarashi N, Takei M, Fujishiro T, Aihara Y, Shiomi S, Muto M, Ito T, Furutsuka K, et al. Radiosynthesis, photoisomerization, biodistribution, and metabolite analysis of 11C-PBB3 as a clinically useful PET probe for imaging of tau pathology. J nucl med. 2014;55(9):1532–8.
- Harada R, Furumoto S, Tago T, Katsutoshi F, Ishiki A, Tomita N, Iwata R, Tashiro M, Arai H, Yanai K, et al. Characterization of the radiolabeled metabolite of tau PET tracer 18F–THK5351. Eur J Nucl Med Mol Imaging. 2016;43:2211–8.
- Chien DT, Bahri S, Szardenings AK, Walsh JC, Mu F, Su MY, Shankle WR, Elizarov A, Kolb HC. Early clinical PET imaging results with the novel PHF-tau radioligand [F-18]-T807. J Alzheimers dis. 2013;34(2):457–68.
- Hostetler ED, Walji AM, Zeng Z, Miller P, Bennacef I, Salinas C, Connolly B, Gantert L, Haley H, Holahan M, et al. Preclinical characterization of 18 F-MK-6240, a promising positron emission tomography (PET) tracer for in vivo quantification of human neurofibrillary tangles (NFTs). J Nucl Med. 2016;57: 1599–1606.
- Lemoine L, Saint-Aubert L, Marutle A, Antoni G, Eriksson JP, Ghetti B, Okamura N, Nennesmo I, Gillberg PG, Nordberg A. Visualization of regional tau deposits using (3)H-THK5117 in Alzheimer brain tissue. Acta Neuropathol Commun. 2015;3:40.
- Harada R, Okamura N, Furumoto S, Tago T, Maruyama M, Higuchi M, Yoshikawa T, Arai H, Iwata R, Kudo Y, et al. Comparison of the binding characteristics of [18 FJTHK-523 and other amyloid imaging tracers to Alzheimer's disease pathology. Eur J Nucl Med Mol Imaging. 2013;40(1):125–32.
- Harada R, Okamura N, Furumoto S, Furukawa K, Ishiki A, Tomita N, Tago T, Hiraoka K, Watanuki S, Shidahara M, et al. 18 F-THK5351: a novel PET radiotracer for imaging neurofibrillary pathology in Alzheimer disease. J nucl med. 2016;57(2):208–14.
- Zhang W, Arteaga J, Cashion DK, Chen G, Gangadharmath U, Gomez LF, Kasi D, Lam C, Liang Q, Liu C, et al. A highly selective and specific PET tracer for imaging of tau pathologies. J Alzheimers dis. 2012;31(3): 601–12.
- Maruyama M, Shimada H, Suhara T, Shinotoh H, Ji B, Maeda J, Zhang MR, Trojanowski JQ, Lee VM, Ono M, et al. Imaging of tau pathology in a tauopathy mouse model and in Alzheimer patients compared to normal controls. Neuron. 2013;79(6):1094–108.

- Declercq L, Celen S, Lecina J, Ahamed M, Tousseyn T, Moechars D, Alcazar J, Ariza M, Fierens K, Bottelbergs A, et al. Comparison of New Tau PET-Tracer Candidates With [18F]T808 and [18F]T807. Mol Imaging. 2016;15:1–15.
- Harada R, Okamura N, Furumoto S, Furukawa K, Ishiki A, Tomita N, Hiraoka K, Watanuki S, Shidahara M, Miyake M, et al. [(18)F]THK-5117 PET for assessing neurofibrillary pathology in Alzheimer's disease. Eur J Nucl Med Mol Imaging. 2015;42(7):1052–61.
- Lowe VJ, Curran G, Fang P, Liesinger AM, Josephs KA, Parisi JE, Kantarci K, Boeve BF, Pandey MK, Bruinsma T, et al. An autoradiographic evaluation of AV-1451 Tau PET in dementia. Acta Neuropathol Commun. 2016;4(1):58.
- Tago T, Furumoto S, Okamura N, Harada R, Adachi H, Ishikawa Y, Yanai K, Iwata R, Kudo Y. Preclinical evaluation of [(18)F]THK-5105 enantiomers: effects of chirality on its effectiveness as a Tau imaging radiotracer. Mol Imaging Biol. 2016;18(2):258–66.
- Ono M, Sahara N, Kumata K, Ji B, Ni R, Koga S, Dickson DW, Trojanowski JQ, Lee VM, Yoshida M, et al. Distinct binding of PET ligands PBB3 and AV-1451 to tau fibril strains in neurodegenerative tauopathies. Brain. 2017. doi:10.1093/brain/aww339.
- Cai L, Qu B, Hurtle BT, Dadiboyena S, Diaz-Arrastia R, Pike VW. Candidate PET radioligand development for neurofibrillary tangles: Two distinct radioligand binding sites identified in postmortem Alzheimer's disease brain. ACS Chem Neurosci. 2016;7(7):897–911.
- Kikuchi A, Okamura N, Hasegawa T, Harada R, Watanuki S, Funaki Y, Hiraoka K, Baba T, Sugeno N, Oshima R, et al. In vivo visualization of tau deposits in corticobasal syndrome by 18F–THK5351 PET. Neurology. 2016;87:2309–16.
- Ishiki A, Harada R, Okamura N, Tomita N, Rowe CC, Villemagne VL, Yanai K, Kudo Y, Arai H, Furumoto S, et al. Tau imaging with [18 F]THK-5351 in progressive supranuclear palsy. Eur J Neurol. 2016;24:130–6.
- Marquie M, Normandin MD, Vanderburg CR, Costantino IM, Bien EA, Rycyna LG, Klunk WE, Mathis CA, Ikonomovic MD, Debnath ML, et al. Validating novel tau positron emission tomography tracer [F-18]-AV-1451 (T807) on postmortem brain tissue. Ann Neurol. 2015;78(5):787–800.
- Sander K, Lashley T, Gami P, Gendron T, Lythgoe MF, Rohrer JD, Schott JM, Revesz T, Fox NC, Arstad E. Characterization of tau positron emission tomography tracer [18 F]AV-1451 binding to postmortem tissue in Alzheimer's disease, primary tauopathies, and other dementias. Alzheimers dement. 2016;12(11):1116–24.
- Brendel M, Jaworska A, Probst F, Overhoff F, Korzhova V, Lindner S, Carlsen J, Bartenstein P, Harada R, Kudo Y, et al. Small-animal PET imaging of Tau pathology with 18 F-THK5117 in 2 transgenic mouse models. J nucl med. 2016;57(5):792–8.
- Duyckaerts C, Potier MC, Delatour B. Alzheimer disease models and human neuropathology: similarities and differences. Acta Neuropathol. 2008;115(1):5–38.
- Baker SL, Lockhart SN, Price JC, He M, Huesman RH, Schonhaut D, Faria J, Rabinovici G, Jagust WJ. Reference Tissue-Based Kinetic Evaluation of 18F-AV-1451 for Tau Imaging. J Nucl Med. 2017;58:332–8.
- Shcherbinin S, Schwarz AJ, Joshi AD, Navitsky M, Flitter M, Shankle WR, Devous MD, Sr., Mintun MA. Kinetics of the tau PET tracer 18 F-AV-1451 (T807) in subjects with normal cognitive function, mild cognitive impairment and Alzheimer's disease. J Nucl Med. 2016;57:1535–42.
- Wooten D, Guehl NJ, Verwer EE, Shoup TM, Yokell DL, Zubcevik N, Vasdev N, Zafonte RD, Johnson KA, El Fakhri G, et al. Pharmacokinetic evaluation of the tau PET radiotracer [18 F]T807 ([18 F]AV-1451) in human subjects. J Nucl Med. 2016; [Epub ahead of print].
- Jonasson M, Wall A, Chiotis K, Saint-Aubert L, Wilking H, Sprycha M, Borg B, Thibblin A, Eriksson J, Sorensen J, et al. Tracer kinetic analysis of (S)-(1)(8)F-THK5117 as a PET tracer for assessing Tau pathology. J nucl med. 2016;57(4):574–81.
- Lockhart SN, Baker SL, Okamura N, Furukawa K, Ishiki A, Furumoto S, Tashiro M, Yanai K, Arai H, Kudo Y, et al. Dynamic PET measures of Tau accumulation in cognitively normal older adults and Alzheimer's disease patients measured using [18 F] THK-5351. PLoS One. 2016;11(6):e0158460.
- Kimura Y, Ichise M, Ito H, Shimada H, Ikoma Y, Seki C, Takano H, Kitamura S, Shinotoh H, Kawamura K, et al. PET quantification of Tau pathology in human brain with 11C-PBB3. J nucl med. 2015;56(9):1359–65.
- Hahn A, Schain M, Erlandsson M, Sjolin P, James GM, Strandberg OT, Hagerstrom D, Lanzenberger R, Jogi J, Olsson TG, et al. Modeling strategies for quantification of in vivo 18 F-AV1451 binding in patients with tau pathology. J Nucl Med. 2016. [Epub ahead of print].
- Barret O, Alagille D, Sanabria S, Comley RA, Weimer RM, Borroni E, Mintun M, Seneca N, Papin C, Morley T, et al. Kinetic Modeling of the Tau PET

Tracer 18 F-AV-1451 in Human Healthy Volunteers and Alzheimer's Disease Subjects. J Nucl Med. 2016. [Epub ahead of print].

- Rodriguez-Vieitez E, Leuzy A, Chiotis K, Saint-Aubert L, Wall A, Nordberg A. Comparability of [18F]THK5317 and [11C]PIB blood flow proxy images with [18F]FDG positron emission tomography in Alzheimer's disease. J Cereb Blood Flow Metab. 2017;37:740–9.
- Rojo LE, Alzate-Morales J, Saavedra IN, Davies P, Maccioni RB. Selective interaction of lansoprazole and astemizole with tau polymers: potential new clinical use in diagnosis of Alzheimer's disease. J Alzheimers dis. 2010;19(2):573–89.
- Okamura N, Suemoto T, Furumoto S, Suzuki M, Shimadzu H, Akatsu H, Yamamoto T, Fujiwara H, Nemoto M, Maruyama M, et al. Quinoline and benzimidazole derivatives: candidate probes for in vivo imaging of tau pathology in Alzheimer's disease. J Neurosci. 2005;25(47):10857–62.
- Walji AM, Hostetler ED, Selnick H, Zeng Z, Miller P, Bennacef I, Salinas C, Connolly B, Gantert L, Holahan M, et al. Discovery of 6-(fluoro-(18)F)-3-(1Hpyrrolo[2,3-c]pyridin-1-yl)isoquinolin-5-amine ([(18)F]-MK-6240): a positron emission tomography (PET) imaging agent for quantification of neurofibrillary tangles (NFTs). J Med Chem. 2016;59(10):4778–89.
- Chiotis K, Saint-Aubert L, Savitcheva I, Jelic V, Andersen P, Jonasson M, Eriksson J, Lubberink M, Almkvist O, Wall A, et al. Imaging in-vivo tau pathology in Alzheimer's disease with THK5317 PET in a multimodal paradigm. Eur J Nucl Med Mol Imaging. 2016;43(9):1686–99.
- Scholl M, Lockhart SN, Schonhaut DR, O'Neil JP, Janabi M, Ossenkoppele R, Baker SL, Vogel JW, Faria J, Schwimmer HD, et al. PET Imaging of Tau Deposition in the Aging Human Brain. Neuron. 2016;89(5):971–82.
- Brier MR, Gordon B, Friedrichsen K, McCarthy J, Stern A, Christensen J, Owen C, Aldea P, Su Y, Hassenstab J, et al. Tau and Abeta imaging, CSF measures, and cognition in Alzheimer's disease. Sci Transl Med. 2016;8(338):338ra366.
- Cho H, Choi JY, Hwang MS, Kim YJ, Lee HM, Lee HS, Lee JH, Ryu YH, Lee MS, Lyoo CH. In vivo cortical spreading pattern of tau and amyloid in the Alzheimer disease spectrum. Ann Neurol. 2016;80(2):247–58.
- Cho H, Choi JY, Hwang MS, Lee JH, Kim YJ, Lee HM, Lyoo CH, Ryu YH, Lee MS. Tau PET in Alzheimer disease and mild cognitive impairment. Neurology. 2016;87(4):375–83.
- Gordon BA, Friedrichsen K, Brier M, Blazey T, Su Y, Christensen J, Aldea P, McConathy J, Holtzman DM, Cairns NJ, et al. The relationship between cerebrospinal fluid markers of Alzheimer pathology and positron emission tomography tau imaging. Brain. 2016;139(Pt 8):2249–60.
- Johnson KA, Schultz A, Betensky RA, Becker JA, Sepulcre J, Rentz D, Mormino E, Chhatwal J, Amariglio R, Papp K, et al. Tau positron emission tomographic imaging in aging and early Alzheimer disease. Ann Neurol. 2016;79(1):110–9.
- Mormino EC, Papp KV, Rentz DM, Schultz AP, LaPoint M, Amariglio R, Hanseeuw B, Marshall GA, Hedden T, Johnson KA et al. Heterogeneity in Suspected Non-Alzheimer Disease Pathophysiology Among Clinically Normal Older Individuals. JAMA Neurol. 2016.
- Ossenkoppele R, Schonhaut DR, Scholl M, Lockhart SN, Ayakta N, Baker SL, O'Neil JP, Janabi M, Lazaris A, Cantwell A, et al. Tau PET patterns mirror clinical and neuroanatomical variability in Alzheimer's disease. Brain. 2016; 139(Pt 5):1551–67.
- Schwarz AJ, Yu P, Miller BB, Shcherbinin S, Dickson J, Navitsky M, Joshi AD, Devous Sr MD, Mintun MS. Regional profiles of the candidate tau PET ligand 18 F-AV-1451 recapitulate key features of Braak histopathological stages. Brain. 2016;139(Pt 5):1539–50.
- Sepulcre J, Schultz AP, Sabuncu M, Gomez-Isla T, Chhatwal J, Becker A, Sperling R, Johnson KA. In vivo Tau, amyloid, and gray matter profiles in the aging brain. J Neurosci. 2016;36(28):7364–74.
- Wang L, Benzinger TL, Su Y, Christensen J, Friedrichsen K, Aldea P, McConathy J, Cairns NJ, Fagan AM, Morris JC, et al. Evaluation of Tau imaging in staging Alzheimer disease and revealing interactions between beta-amyloid and tauopathy. JAMA Neurol. 2016;73(9):1070–7.
- Rentz DM, Mormino EC, Papp KV, Betensky RA, Sperling RA, Johnson KA. Cognitive resilience in clinical and preclinical Alzheimer's disease: the Association of Amyloid and Tau Burden on cognitive performance. Brain Imaging Behav. 2016; StartFragment doi:10.1007/s11682-016-9640-4.
- Dubois B, Feldman HH, Jacova C, Hampel H, Molinuevo JL, Blennow K, DeKosky ST, Gauthier S, Selkoe D, Bateman R, et al. Advancing research diagnostic criteria for Alzheimer's disease: the IWG-2 criteria. Lancet Neurol. 2014;13(6):614–29.
- 67. Dubois B, Hampel H, Feldman HH, Scheltens P, Aisen P, Andrieu S, Bakardjian H, Benali H, Bertram L, Blennow K, et al. Preclinical Alzheimer's

disease: Definition, natural history, and diagnostic criteria. Alzheimers dement. 2016;12(3):292–323.

- Okamura N, Harada R, Furumoto S, Arai H, Yanai K, Kudo Y. Tau PET imaging in Alzheimer's disease. Curr Neurol Neurosci Rep. 2014;14(11):500.
- Villemagne VL, Furumoto S, Fodero-Tavoletti MT, Mulligan RS, Hodges J, Harada R, Yates P, Piguet O, Pejoska S, Dore V, et al. In vivo evaluation of a novel tau imaging tracer for Alzheimer's disease. Eur J Nucl Med Mol Imaging. 2014;41(5):816–26.
- Betthauser T, Lao PJ, Murali D, Barnhart TE, Furumoto S, Okamura N, Stone CK, Johnson SC, Christian BT. In vivo comparison of tau radioligands 18 F-THK-5351 and 18 F-THK-5317. J Nucl Med. 2016; [Epub ahead of print].
- Ossenkoppele R, Cohn-Sheehy BI, La Joie R, Vogel JW, Moller C, Lehmann M, van Berckel BN, Seeley WW, Pijnenburg YA, Gorno-Tempini ML, et al. Atrophy patterns in early clinical stages across distinct phenotypes of Alzheimer's disease. Hum Brain Mapp. 2015;36(11):4421–37.
- Lam B, Masellis M, Freedman M, Stuss DT, Black SE. Clinical, imaging, and pathological heterogeneity of the Alzheimer's disease syndrome. Alzheimers res ther. 2013;5(1):1.
- 73. Dronse J, Fliessbach K, Bischof GN, von Reutern B, Hammes J, Kuhnert G, Neumaier B, Onur OA, Kukolja J, van Eimeren T, et al. In vivo Patterns of Tau Pathology, Amyloid-beta Burden, and Neuronal Dysfunction in Clinical Variants of Alzheimer's Disease. J Alzheimers Dis. 2017;55:465–71.
- Ossenkoppele R, Schonhaut DR, Baker SL, O'Neil JP, Janabi M, Ghosh PM, Santos M, Miller ZA, Bettcher BM, Gorno-Tempini ML, et al. Tau, amyloid, and hypometabolism in a patient with posterior cortical atrophy. Ann Neurol. 2015;77(2):338–42.
- Pontecorvo MJ, Devous MD, Sr., Navitsky M, Lu M, Salloway S, Schaerf FW, Jennings D, Arora AK, McGeehan A, Lim NC, et al. Relationships between flortaucipir PET tau binding and amyloid burden, clinical diagnosis, age and cognition. Brain. 2017; doi:10.1093/brain/aww334.
- Marshall GA, Fairbanks LA, Tekin S, Vinters HV, Cummings JL. Early-onset Alzheimer's disease is associated with greater pathologic burden. J Geriatr Psychiatry Neurol. 2007;20(1):29–33.
- Saint-Aubert L, Almkvist O, Chiotis K, Almeida R, Wall A, Nordberg A. Regional tau deposition measured by [18 F]THK5317 positron emission tomography is associated to cognition via glucose metabolism in Alzheimer's disease. Alzheimers res ther. 2016;8(1):38.
- Ishiki A, Okamura N, Furukawa K, Furumoto S, Harada R, Tomita N, Hiraoka K, Watanuki S, Ishikawa Y, Tago T, et al. Longitudinal Assessment of Tau Pathology in Patients with Alzheimer's Disease Using [18 F]THK-5117 Positron Emission Tomography. PLoS One. 2015;10(10):e0140311.
- 79. Sperling RA, Aisen PS, Beckett LA, Bennett DA, Craft S, Fagan AM, Iwatsubo T, Jack Jr CR, Kaye J, Montine TJ, et al. Toward defining the preclinical stages of Alzheimer's disease: recommendations from the national institute on aging-Alzheimer's association workgroups on diagnostic guidelines for Alzheimer's disease. Alzheimers dement. 2011;7(3):280–92.
- Dubois B, Feldman HH, Jacova C, Cummings JL, Dekosky ST, Barberger-Gateau P, Delacourte A, Frisoni G, Fox NC, Galasko D, et al. Revising the definition of Alzheimer's disease: a new lexicon. Lancet Neurol. 2010;9(11):1118–27.
- Benzinger TL, Blazey T, Jack Jr CR, Koeppe RA, Su Y, Xiong C, Raichle ME, Snyder AZ, Ances BM, Bateman RJ, et al. Regional variability of imaging biomarkers in autosomal dominant Alzheimer's disease. Proc Natl Acad Sci U S A. 2013;110(47):E4502–4509.
- Rodriguez-Vieitez E, Saint-Aubert L, Carter SF, Almkvist O, Farid K, Scholl M, Chiotis K, Thordardottir S, Graff C, Wall A, et al. Diverging longitudinal changes in astrocytosis and amyloid PET in autosomal dominant Alzheimer's disease. Brain. 2016;139(Pt 3):922–36.
- Boeve BF, Maraganore DM, Parisi JE, Ahlskog JE, Graff-Radford N, Caselli RJ, Dickson DW, Kokmen E, Petersen RC. Pathologic heterogeneity in clinically diagnosed corticobasal degeneration. Neurology. 1999;53(4): 795–800.
- Josephs KA, Dickson DW. Diagnostic accuracy of progressive supranuclear palsy in the society for progressive supranuclear palsy brain bank. Mov disord. 2003;18(9):1018–26.
- Forman MS, Zhukareva V, Bergeron C, Chin SS, Grossman M, Clark C, Lee VM, Trojanowski JQ. Signature tau neuropathology in gray and white matter of corticobasal degeneration. Am J Pathol. 2002;160(6):2045–53.
- Steele JC, Richardson JC, Olszewski J. Progressive supranuclear palsy. A heterogeneous degeneration involving the brain stem, basal ganglia and cerebellum with vertical gaze and pseudobulbar palsy, nuchal dystonia and dementia. Arch Neurol. 1964;10:333–59.

- Smith R, Schain M, Nilsson C, Strandberg O, Olsson T, Hagerstrom D, Jogi J, Borroni E, Scholl M, Honer M, et al. Increased basal ganglia binding of 18 F-AV-1451 in patients with progressive supranuclear palsy. Mov Disord. 2017; 32:108–14.
- Cho H, Choi JY, Hwang MS, Lee SH, Ryu YH, Lee MS, Lyoo CH. Subcortical 18 F-AV-1451 binding patterns in progressive supranuclear palsy. Mov Disord. 2017;32:134–40.
- Whitwell JL, Lowe VJ, Tosakulwong N, Weigand SD, Senjem ML, Schwarz CG, Spychalla AJ, Petersen RC, Jack CR, Jr., Josephs KA. [18 F]AV-1451 tau positron emission tomography in progressive supranuclear palsy. Mov Disord. 2017;32:124–33.
- Horvath J, Herrmann FR, Burkhard PR, Bouras C, Kovari E. Neuropathology of dementia in a large cohort of patients with Parkinson's disease. Parkinsonism Relat Disord. 2013;19(10):864–8. discussion 864.
- Jellinger KA, Attems J. Prevalence and impact of vascular and Alzheimer pathologies in Lewy body disease. Acta Neuropathol. 2008; 115(4):427–36.
- 92. Jellinger KA, Seppi K, Wenning GK, Poewe W. Impact of coexistent Alzheimer pathology on the natural history of Parkinson's disease. J Neural Transm (Vienna). 2002;109(3):329–39.
- Gomperts SN, Marquie M, Locascio JJ, Bayer S, Johnson KA, Growdon JH. PET radioligands reveal the basis of dementia in Parkinson's disease and dementia with lewy bodies. Neurodegener Dis. 2016; 16(1–2):118–24.
- Kantarci K, Lowe VJ, Boeve BF, Senjem ML, Tosakulwong N, Lesnick TG, Spychalla AJ, Gunter JL, Fields JA, Graff-Radford J, et al. AV-1451 tau and beta-amyloid positron emission tomography imaging in dementia with Lewy bodies. Ann Neurol. 2017;81:58–67.
- Hansen AK, Knudsen K, Lillethorup TP, Landau AM, Parbo P, Fedorova T, Audrain H, Bender D, Ostergaard K, Brooks DJ, et al. In vivo imaging of neuromelanin in Parkinson's disease using 18 F-AV-1451 PET. Brain. 2016; 139(Pt 7):2039–49.
- Bevan Jones WR, Cope TE, Passamonti L, Fryer TD, Hong YT, Aigbirhio F, Kril JJ, Forrest SL, Allinson K, Coles JP, et al. [18 F]AV-1451 PET in behavioral variant frontotemporal dementia due to MAPT mutation. Ann Clin Transl Neurol. 2016;3(12):940–7.
- Smith R, Puschmann A, Scholl M, Ohlsson T, van Swieten J, Honer M, Englund E, Hansson O. 18 F-AV-1451 tau PET imaging correlates strongly with tau neuropathology in MAPT mutation carriers. Brain. 2016;139(Pt 9):2372–9.
- Lindquist SG, Holm IE, Schwartz M, Law I, Stokholm J, Batbayli M, Waldemar G, Nielsen JE. Alzheimer disease-like clinical phenotype in a family with FTDP-17 caused by a MAPT R406W mutation. Eur j neurol. 2008;15(4):377–85.
- Jack Jr CR, Knopman DS, Weigand SD, Wiste HJ, Vemuri P, Lowe V, Kantarci K, Gunter JL, Senjem ML, Ivnik RJ, et al. An operational approach to national institute on aging-Alzheimer's association criteria for preclinical Alzheimer disease. Ann Neurol. 2012;71(6):765–75.
- Duyckaerts C, Braak H, Brion JP, Buee L, Del Tredici K, Goedert M, Halliday G, Neumann M, Spillantini MG, Tolnay M, et al. PART is part of Alzheimer disease. Acta Neuropathol. 2015;129(5):749–56.
- 101. Crary JF, Trojanowski JQ, Schneider JA, Abisambra JF, Abner EL, Alafuzoff I, Arnold SE, Attems J, Beach TG, Bigio EH, et al. Primary age-related tauopathy (PART): a common pathology associated with human aging. Acta Neuropathol. 2014;128(6):755–66.
- Braak H, Alafuzoff I, Arzberger T, Kretzschmar H, Del Tredici K. Staging of Alzheimer disease-associated neurofibrillary pathology using paraffin sections and immunocytochemistry. Acta Neuropathol. 2006;112(4):389–404.
- 103. Jack Jr CR, Knopman DS, Jagust WJ, Petersen RC, Weiner MW, Aisen PS, Shaw LM, Vemuri P, Wiste HJ, Weigand SD, et al. Tracking pathophysiological processes in Alzheimer's disease: an updated hypothetical model of dynamic biomarkers. Lancet Neurol. 2013;12(2):207–16.
- 104. Okamura N, Furumoto S, Fodero-Tavoletti MT, Mulligan RS, Harada R, Yates P, Pejoska S, Kudo Y, Masters CL, Yanai K, et al. Non-invasive assessment of Alzheimer's disease neurofibrillary pathology using 18 F-THK5105 PET. Brain. 2014;137(Pt 6):1762–71.
- Bischof GN, Jessen F, Fliessbach K, Dronse J, Hammes J, Neumaier B, Onur O, Fink GR, Kukolja J, Drzezga A, et al. Impact of tau and amyloid burden on glucose metabolism in Alzheimer's disease. Ann Clin Transl Neurol. 2016; 3(12):934–9.
- Kester MI, van der Vlies AE, Blankenstein MA, Pijnenburg YA, van Elk EJ, Scheltens P, van der Flier WM. CSF biomarkers predict rate of cognitive decline in Alzheimer disease. Neurology. 2009;73(17):1353–8.

- Fagan AM, Xiong C, Jasielec MS, Bateman RJ, Goate AM, Benzinger TL, Ghetti B, Martins RN, Masters CL, Mayeux R, et al. Longitudinal change in CSF biomarkers in autosomal-dominant Alzheimer's disease. Sci Transl Med. 2014;6(226):226ra230.
- Palmqvist S, Mattsson N, Hansson O, Alzheimer's Disease Neuroimaging I. Cerebrospinal fluid analysis detects cerebral amyloid-beta accumulation earlier than positron emission tomography. Brain. 2016;139(Pt 4):1226–36.
- Chhatwal JP, Schultz AP, Marshall GA, Boot B, Gomez-Isla T, Dumurgier J, LaPoint M, Scherzer C, Roe AD, Hyman BT, et al. Temporal T807 binding correlates with CSF tau and phospho-tau in normal elderly. Neurology. 2016;87(9):920–6.
- 110. Josephs KA, Whitwell JL, Tacik P, Duffy JR, Senjem ML, Tosakulwong N, Jack CR, Lowe V, Dickson DW, Murray ME. [18F]AV-1451 tau-PET uptake does correlate with quantitatively measured 4R-tau burden in autopsy-confirmed corticobasal degeneration. Acta Neuropathol. 2016;132:931–3.
- 111. Marquie M, Normandin MD, Meltzer AC, Siao Tick Chong M, Andrea NV, Anton-Fernandez A, Klunk WE, Mathis CA, Ikonomovic MD, Debnath M, et al. Pathological correlations of [F-18]-AV-1451 imaging in non-Alzheimer tauopathies. Ann Neurol. 2017;81:117–28.
- 112. McMillan CT, Irwin DJ, Nasrallah I, Phillips JS, Spindler M, Rascovsky K, Ternes K, Jester C, Wolk DA, Kwong LK, et al. Multimodal evaluation demonstrates in vivo 18 F-AV-1451 uptake in autopsy-confirmed corticobasal degeneration. Acta Neuropathol. 2016; 132:935–7.
- 113. Smith R, Scholl M, Honer M, Nilsson CF, Englund E, Hansson O. Tau neuropathology correlates with FDG-PET, but not AV-1451-PET, in progressive supranuclear palsy. Acta Neuropathol. 2017;133(1):149–51.
- 114. Human Amyloid Imaging Conference Book of Abstract. Human Amyloid Imaging: 11–13 January 2017. Miami: World Events Forum, Inc.; 2017.
- 115. Alzheimer's Association International Conference Book of Abstract. In: Alzheimer's Association International Conference (AAIC): 18–23 July 2015; Washington; Elsevier; 2015. p. 283.
- Jack Jr CR, Bennett DA, Blennow K, Carrillo MC, Feldman HH, Frisoni GB, Hampel H, Jagust WJ, Johnson KA, Knopman DS, et al. A/T/N: An unbiased descriptive classification scheme for Alzheimer disease biomarkers. Neurology. 2016;87(5):539–47.
- 117. Smith R, Wibom M, Olsson T, Hagerstrom D, Jogi J, Rabinovici GD, Hansson O. Posterior accumulation of Tau and concordant hypometabolism in an early-onset Alzheimer's disease patient with presenilin-1 mutation. J Alzheimers dis. 2016;51(2):339–43.
- Romero I, Jorgensen P, Bolwig G, Fraser PE, Rogaeva E, Mann D, Havsager AM, Jorgensen AL. A presenilin-1 Thr116Asn substitution in a family with early-onset Alzheimer's disease. Neuroreport. 1999;10(11): 2255–60.
- 119. Dickstein DL, Pullman MY, Fernandez C, Short JA, Kostakoglu L, Knesaurek K, Soleimani L, Jordan BD, Gordon WA, Dams-O'Connor K, et al. Cerebral [18 F]T807/ AV1451 retention pattern in clinically probable CTE resembles pathognomonic distribution of CTE tauopathy. Transl Psychiatry. 2016;6(9):e900.
- 120. Mitsis EM, Riggio S, Kostakoglu L, Dickstein DL, Machac J, Delman B, Goldstein M, Jennings D, D'Antonio E, Martin J, et al. Tauopathy PET and amyloid PET in the diagnosis of chronic traumatic encephalopathies: studies of a retired NFL player and of a man with FTD and a severe head injury. Transl Psychiatry. 2014;4:e441.
- 121. Klunk WE, Koeppe RA, Price JC, Benzinger TL, Devous Sr MD, Jagust WJ, Johnson KA, Mathis CA, Minhas D, Pontecorvo MJ, et al. The centiloid project: standardizing quantitative amyloid plaque estimation by PET. Alzheimers dement. 2015;11(1):1–15. e11-14.
- 122. Panza F, Solfrizzi V, Seripa D, Imbimbo BP, Lozupone M, Santamato A, Zecca C, Barulli MR, Bellomo A, Pilotto A, et al. Tau-centric targets and drugs in clinical development for the treatment of Alzheimer's disease. Biomed Res Int. 2016;2016:3245935.
- 123. Gauthier S, Feldman HH, Schneider LS, Wilcock GK, Frisoni GB, Hardlund JH, Moebius HJ, Bentham P, Kook KA, Wischik DJ, et al. Efficacy and safety of tau-aggregation inhibitor therapy in patients with mild or moderate Alzheimer's disease: a randomised, controlled, double-blind, parallel-arm, phase 3 trial. Lancet. 2016; 388:2873–84.
- 124. Novak P, Schmidt R, Kontsekova E, Zilka N, Kovacech B, Skrabana R, Vince-Kazmerova Z, Katina S, Fialova L, Prcina M, et al. Safety and immunogenicity of the tau vaccine AADvac1 in patients with Alzheimer's disease: a randomised, double-blind, placebo-controlled, phase 1 trial. Lancet Neurol. 2017;16(2):123–34.
- 125. Harada R, Okamura N, Furumoto S, Tago T, Yanai K, Arai H, Kudo Y: Characteristics of Tau and Its Ligands in PET Imaging. Biomolecules. 2016;6:7.

Submit your next manuscript to BioMed Central and we will help you at every step:

- We accept pre-submission inquiries
- Our selector tool helps you to find the most relevant journal
- We provide round the clock customer support
- Convenient online submission
- Thorough peer review
- Inclusion in PubMed and all major indexing services
- Maximum visibility for your research

Submit your manuscript at www.biomedcentral.com/submit

